Timeline

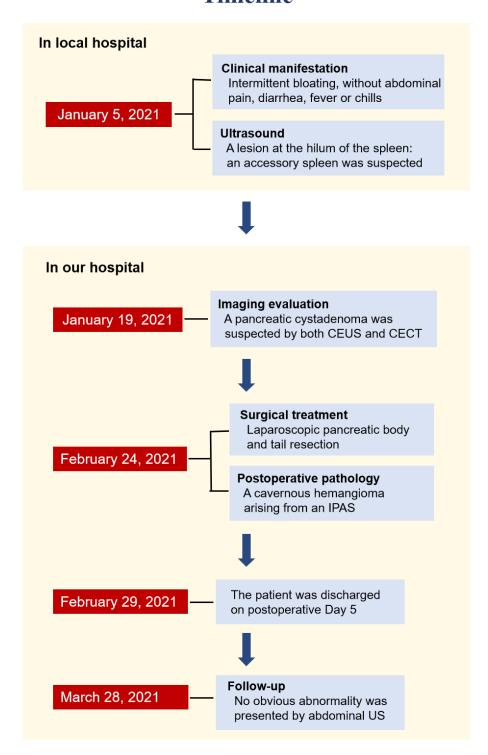

Supplementary figure 1 Timeline of the patient's treatment from the detection of the cystic pancreatic lesion to the confirmation of cavernous hemangioma arising from the intrapancreatic accessory spleen by post-operative pathology.