World Journal of *Clinical Cases*

World J Clin Cases 2019 March 6; 7(5): 548-690



ORIGINAL ARTICLE**Retrospective Study**

- 548 Clinical presentation and early predictors for poor outcomes in pediatric myocarditis: A retrospective study
Rodriguez-Gonzalez M, Sanchez-Codez MI, Lubian-Gutierrez M, Castellano-Martinez A

Observational Study

- 562 Safety of an improved patent ductus arteriosus occluder for transcatheter closure of perimembranous ventricular septal defects with abnormally attached tricuspid chordae tendineae
He L, Du YJ, Cheng GS, Zhang YS

META-ANALYSIS

- 572 Adiponectin gene polymorphisms and risk of gestational diabetes mellitus: A meta-analysis
Huang LT, Wu SL, Liao X, Ma SJ, Tan HZ
- 585 Maternal serum level of resistin is associated with risk for gestational diabetes mellitus: A meta-analysis
Hu SM, Chen MS, Tan HZ
- 600 Docetaxel, cisplatin, and 5-fluorouracil compared with epirubicin, cisplatin, and 5-fluorouracil regimen for advanced gastric cancer: A systematic review and meta-analysis
Li B, Chen L, Luo HL, Yi FM, Wei YP, Zhang WX

CASE REPORT

- 616 Sustained complete response to erlotinib in squamous cell carcinoma of the head and neck: A case report
Thinn MM, Hsueh CT, Hsueh CT
- 623 Exercise-induced anaphylaxis with an Ayurvedic drug as cofactor: A case report
Losa F, Deidda M, Firinu D, Martino MLD, Barca MP, Giacco SD
- 628 Diagnostic detection with cardiac tomography and resonance of extremely rare coronary anomaly: A case report and review of literature
Schicchi N, Fogante M, Giuseppetti GM, Giovagnoni A
- 636 Fatal meningococcal meningitis in a 2-year-old child: A case report
Mularski A, Žaba C
- 642 Perioperative topical ascorbic acid for the prevention of phacoemulsification-related corneal endothelial damage: Two case reports and review of literature
Lee CY, Chen HT, Hsueh YJ, Chen HC, Huang CC, Meir YJJ, Cheng CM, Wu WC

- 650** Application of computer-assisted navigation in treating congenital maxillomandibular syngnathia: A case report
Lin LQ, Bai SS, Wei M
- 656** Concomitant paraganglioma and thyroid carcinoma: A case report
Lin B, Yang HY, Yang HJ, Shen SY
- 663** Rare empty sella syndrome found after postoperative hypotension and respiratory failure: A case report
Guo P, Xu ZJ, Hu CE, Zheng YY, Xu DF
- 668** Use of tunnel endoscopy for diagnosis of obscure submucosal esophageal adenocarcinoma: A case report and review of the literature with emphasis on causes of esophageal stenosis
Liu S, Wang N, Yang J, Yang JY, Shi ZH
- 676** Intrauterine cystic adenomyosis: Report of two cases
Fan YY, Liu YN, Li J, Fu Y
- 684** Melanotic Xp11-associated tumor of the sigmoid colon: A case report
Wang G, Li GG, Zhu SM, Cai BJ, Yu PJ, Zhang CW

ABOUT COVER

Editorial Board Member of *World Journal of Clinical Cases*, Manel Sabate, MD, PhD, Associate Professor, Interventional Cardiology Department, Clinic University Hospital, Barcelona 08036, Spain

AIMS AND SCOPE

World Journal of Clinical Cases (*World J Clin Cases*, *WJCC*, online ISSN 2307-8960, DOI: 10.12998) is a peer-reviewed open access academic journal that aims to guide clinical practice and improve diagnostic and therapeutic skills of clinicians.

The primary task of *WJCC* is to rapidly publish high-quality Case Report, Clinical Management, Editorial, Field of Vision, Frontier, Medical Ethics, Original Articles, Meta-Analysis, Minireviews, and Review, in the fields of allergy, anesthesiology, cardiac medicine, clinical genetics, clinical neurology, critical care, dentistry, dermatology, emergency medicine, endocrinology, family medicine, gastroenterology and hepatology, etc.

INDEXING/ABSTRACTING

The *WJCC* is now indexed in PubMed, PubMed Central, Science Citation Index Expanded (also known as SciSearch®), and Journal Citation Reports/Science Edition. The 2018 Edition of Journal Citation Reports cites the 2017 impact factor for *WJCC* as 1.931 (5-year impact factor: N/A), ranking *WJCC* as 60 among 154 journals in Medicine, General and Internal (quartile in category Q2).

RESPONSIBLE EDITORS FOR THIS ISSUE

Responsible Electronic Editor: *Ying-Na Bian* Proofing Editorial Office Director: *Jin-Lei Wang*

NAME OF JOURNAL

World Journal of Clinical Cases

ISSN

ISSN 2307-8960 (online)

LAUNCH DATE

April 16, 2013

FREQUENCY

Semimonthly

EDITORS-IN-CHIEF

Dennis A Bloomfield, Sandro Vento

EDITORIAL BOARD MEMBERS

<https://www.wjnet.com/2307-8960/editorialboard.htm>

EDITORIAL OFFICE

Jin-Lei Wang, Director

PUBLICATION DATE

March 6, 2019

COPYRIGHT

© 2019 Baishideng Publishing Group Inc

INSTRUCTIONS TO AUTHORS

<https://www.wjnet.com/bpg/gerinfo/204>

GUIDELINES FOR ETHICS DOCUMENTS

<https://www.wjnet.com/bpg/GerInfo/287>

GUIDELINES FOR NON-NATIVE SPEAKERS OF ENGLISH

<https://www.wjnet.com/bpg/gerinfo/240>

PUBLICATION MISCONDUCT

<https://www.wjnet.com/bpg/gerinfo/208>

ARTICLE PROCESSING CHARGE

<https://www.wjnet.com/bpg/gerinfo/242>

STEPS FOR SUBMITTING MANUSCRIPTS

<https://www.wjnet.com/bpg/GerInfo/239>

ONLINE SUBMISSION

<https://www.f6publishing.com>

Exercise-induced anaphylaxis with an Ayurvedic drug as cofactor: A case report

Francesca Losa, Margherita Deidda, Davide Firinu, Maria Luisa Di Martino, Maria Pina Barca, Stefano Del Giacco

ORCID number: Francesca Losa (0000-0003-2315-4558); Margherita Deidda (0000000222112594); Davide Firinu (0000-0002-5768-391X); Maria Luisa Di Martino (0000-0001-5878-2090); Maria Pina Barca (0000-0002-0335-6438); Stefano Del Giacco (0000-0002-4517-1749).

Author contributions: Losa F, Deidda M and Firinu D were responsible for the data analysis and interpretation and contributed to writing the manuscript; Losa F, Firinu D and Di Martino ML were responsible for the data selection and clinical interpretation of the data; all authors read and approved the final manuscript.

Informed consent statement: The patient gave written consent, however, the authors made efforts to remove identifying information to protect the privacy of the patient.

Conflict-of-interest statement: There are no conflicts of interest relevant to this article to disclose from any of the authors.

CARE Checklist (2016) statement: The authors have read the CARE Checklist (2016), and the manuscript was prepared and revised according to the CARE Checklist (2016).

Open-Access: This article is an open-access article which was selected by an in-house editor and fully peer-reviewed by external reviewers. It is distributed in accordance with the Creative Commons Attribution Non

Francesca Losa, Margherita Deidda, Davide Firinu, Maria Luisa Di Martino, Maria Pina Barca, Stefano Del Giacco, Department of Medical Sciences and Public Health and Unit of Allergy and Clinical Immunology, University Hospital “Duilio Casula”, University of Cagliari, Monserrato 09042, Italy

Corresponding author: Davide Firinu, MD, PhD, Assistant Professor, Doctor, Research Fellow, Department of Medical Sciences and Public Health and Unit of Allergy and Clinical Immunology, University Hospital “Duilio Casula”, University of Cagliari, Asse Didattico “E1” Medicina, Cittadella Universitaria, Cagliari 09142, Italy. davide.firinu@unica.it
Telephone: +39-70-51096128
Fax: +39-70-51096227

Abstract

BACKGROUND

The practice of Indian Ayurvedic medicine is spreading in Western countries and Shilajit is one of the most used drugs, for its antioxidant activities and immunomodulatory effects. Albeit Shilajit has showed a high degree of safety, it can act as cofactor of anaphylaxis, especially in condition at high risk, such as mast cell activation syndrome (MCAS). We reported this case to sensitize practitioners to investigate to the use of complementary and alternative medicine, in case of exercise-induced anaphylaxis (EIAN).

CASE SUMMARY

A 43-year-old woman, working as a dance teacher, developed urticaria after ingestion of rice, tuna and Shilajit, which did not respond to intramuscular corticosteroids. Subsequently, she developed dyspnoea and hypotension with loss of consciousness that arose 1 h after sexual activity. The patient did not refer personal history of atopy. Specific IgE for main food allergens resulted negative, with total IgE levels of 14 IU/L. Oral provocation test with Shilajit was not performed because the patient refused, but we performed prick-by-prick and patch test that resulted negative. Serum tryptase at the time of anaphylaxis was 20.6 µg/L that fell down to of 10.6 µg/L after therapy, but has remained at the high value after two days and during the follow-up. We performed an analysis of the *c-KIT* gene in peripheral blood, which was negative. We felt the diagnosis consistent with EIAN in a patient with a possible MCAS.

CONCLUSION

In Western countries the use of drugs from Ayurvedic medicine is more common than in the past. These substances can be cofactors of anaphylaxis in patients with

Commercial (CC BY-NC 4.0) license, which permits others to distribute, remix, adapt, build upon this work non-commercially, and license their derivative works on different terms, provided the original work is properly cited and the use is non-commercial. See: <http://creativecommons.org/licenses/by-nc/4.0/>

Manuscript source: Invited manuscript

Received: December 19, 2018

Peer-review started: December 20, 2018

First decision: January 19, 2019

Revised: February 3, 2019

Accepted: February 18, 2019

Article in press: February 18, 2019

Published online: March 6, 2019

risk factors.

Key words: Indian Ayurvedic medicine; Anaphylaxis; Exercise-induced anaphylaxis; Mast cell activation syndrome; Case report

©The Author(s) 2019. Published by Baishideng Publishing Group Inc. All rights reserved.

Core tip: This case report describes, for the first time, the role of drugs belonging to complementary and alternative medicine (CAM) in triggering anaphylaxis. Owing to the increase in their consumption in Western countries, these drugs should be considered as potential cofactor in conditions with a high risk of anaphylaxis, such as exercise-induced anaphylaxis and mast cell activation syndrome. This experience may be useful to give insight to practitioners about CAM and potential adverse drug reactions.

Citation: Losa F, Deidda M, Firinu D, Martino MLD, Barca MP, Giacco SD. Exercise-induced anaphylaxis with an Ayurvedic drug as cofactor: A case report. *World J Clin Cases* 2019; 7(5): 623-627

URL: <https://www.wjnet.com/2307-8960/full/v7/i5/623.htm>

DOI: <https://dx.doi.org/10.12998/wjcc.v7.i5.623>

INTRODUCTION

Anaphylaxis is defined as a “severe, life-threatening systemic hypersensitivity reaction”^[1]. The most common triggers are medications, insect stings, and foods. Exercise-induced anaphylaxis (EIAN) is a rare, unpredictable, and potentially fatal syndrome in which the occurrence of anaphylaxis coincides with exercise or physical activity. EIAN may occur after the ingestion of food, either pre- or post-exercise (Food-Dependent Exercise-Induced Anaphylaxis - FDEIAN), or independently of food ingestion (Non-Food Dependent Exercise-Induced Anaphylaxis^[2]). When a Non-Food-Dependent form is identified, patients should be evaluated for mast cell activation syndrome (MCAS), which encompasses a group of diseases characterized by symptoms due to release of mast-cell mediators^[3]. Shilajit is a herbo-mineral compound, derived from mountain regions of Asia, and consists of organic substances, divided into variable humic and non-humic proportions. The active components of Shilajit are dibenzo-alpha-pyrones and related metabolites; organic acids, such as fulvic acid; and inorganic constituents. It is one of most commonly used drugs in Indian Ayurvedic medicine, a complementary and alternative medicine (CAM). No data are available regarding anaphylaxis or allergic reactions elicited by Shilajit^[4]. Here, we report a case of a woman who developed anaphylaxis after intense physical activity and ingestion of Shilajit.

CASE PRESENTATION

Chief complaints and history of present illness

A 43-year-old woman, a dance teacher, started taking a drug containing Shilajit in April 2017, at a dose of 400 mg/d. In July, she decided to increase the dose to 800 mg/d. The first day of the Shilajit dose increase, taken with a meal of rice and tuna, she developed urticaria, after one hour from the meal, immediately subsequent to intense physical activity. The hives appeared on thorax, neck, and arms and decreased after intramuscular corticosteroids, but did not disappear completely. The patient decided to stop taking Shilajit. Despite the symptoms, the patient also went to the beach that day and sunbathed for hours. The next day, one hour after sexual activity and a meal based again on rice, she developed angioedema, dyspnea, and hypotension with syncope that resolved after the administration of adrenaline, intravenous corticosteroids, and H1 and H2 antihistamines in the Emergency Department. She denied the assumption of alcohol, menses and she did not present sign or symptoms of infection.

Personal and family history

The patient’s personal history and laboratory results were not suggestive of allergy, as

summarized in [Table 1](#).

Laboratory examinations

Serum tryptase (ST) level at the time of anaphylaxis was 20.6 µg/L (normal level: 1–15 µg/L), and its progression is shown in [Figure 1](#). Prick-by-prick and patch-testing with Shilajit were negative in the patient and in the controls, which were tested to exclude a false-positive result. Exercise test after a meal without Shilajit was negative, and an oral provocation test was not performed, due to patient refusal. To evaluate the hypothesis of an underlying MCAS, despite being the first anaphylaxis episode, we performed an analysis of the c-KIT gene in peripheral blood, which was negative (allele-specific real time quantitative PCR assay, ABI PRISM 7500 FAST, ThermoScientific, Uppsala, Sweden). We did not perform bone marrow biopsy, due to a low probability of clonal mast-cell syndrome, according to the Spanish Network on Mastocytosis (REMA) protocol^[5]. During hospitalization, oral prednisone and antihistamines were administered and rapidly tapered until discontinuation.

FINAL DIAGNOSIS

Urticarial.

TREATMENT

At discharge, we prescribed epinephrine auto-injector and she was advised to avoid potential triggers, such as intense physical activity, for at least four hours after meals.

OUTCOME AND FOLLOW-UP

In the following months, the patient did not experience further episodes of urticaria or other symptoms. She did not change her eating habits, including the intake of rice and tuna, or physical activity. ST remained elevated during the follow-up.

DISCUSSION

The use of CAM drugs from Asia is rapidly increasing in Western countries. Shilajit is one of the substances most used in Ayurvedic medicine for its therapeutic antioxidant and anti-inflammatory properties, as well as its alleged antioxidant and immunomodulatory effects^[4]. There has been only one *in vitro* study where fulvic acid has shown an inhibitory effect on human leukemia basophil (KU812) cells^[6]. The active constituent of Shilajit are dibenzo- α -pyrones and related metabolites and fulvic acid. The pure extract of Shilajit is often made impure by contaminations of mycotoxins, heavy metal ions or reactive free radicals, so it is mandatory purify the substance before the use^[7]. No studies on the pharmacokinetics and pharmacodynamics are available and there are no reports of adverse or hypersensitivity reactions to Shilajit, its components, or other drugs belonging to CAM^[8].

MCAS is characterized by recurrent symptoms due to the release of mast-cell mediators, which correspond to an increase of ST level. Moreover, a prompt response to anti-mediator therapy and the exclusion of primary and secondary causes of mast cell activation are required for diagnosis^[9]. MCAS is one of the differential diagnoses in cases of anaphylaxis. Although hymenoptera stings are the triggers responsible for most of the life-threatening reactions, drugs and foods can also cause anaphylaxis, in association with physical activity or exposure to heat. The case we here report was challenging for the time interval between the ingestion of Shilajit at an increased dose and the physical activity, in conjunction with a negative diagnostic work-up, which made a diagnosis of FEIAn not likely. On the contrary, the time course of the reaction and the presence of several triggers made more likely a diagnosis of EIAAn. Moreover, the lack of other episodes of anaphylaxis in the past twelve months and during the follow-up is not consistent with a diagnosis of idiopathic anaphylaxis^[10]. The persistent increase of ST level over time raises the suspicion of MCAS.

Both elevated basal ST level (> 20 µg/L) and an increase of 20% plus 2 µg/L over the basal level are suggestive of mast cell activation and satisfy MCAS criteria. We performed a c-KIT mutational analysis by rtPCR using peripheral blood, and the results were negative. The sensitivity of this technique on peripheral blood is quite low. Indeed, some MCAS patients may carry the D816V KIT mutation but there are

Table 1 Patient characteristics and laboratory data

Patient characteristics	Laboratory data
Age, yr	43
BMI, kg/m ²	23
Family history of atopy	Negative
ADR (antibiotics, NSAID, anesthetics, contrast agents)	No
Bone mineral density	T score - 0.7
FEV1	Normal
Chest radiograph	Normal
Abdomen ultrasonography	Normal
Skin Prick Test (foods and aeroallergens)	Negative
Blood test results	
Total IgE	14.8 KU/L
Specific IgE ¹	
Wheat	0.00 KU/L
rTri a 19	0.00 KU/L
rTri a 14 LPT	0.00 KU/L
Alpha-amylase	0.00 KU/L
Rice	0.00 KU/L
Oats	0.00 KU/L
Barley	0.00 KU/L
Tuna	0.00 KU/L
Soy	0.00 KU/L
rPru p 3	0.00 KU/L
Nut	0.00 KU/L
Walnut	0.00 KU/L
Latex	0.04 KU/L

¹ImmunoCAP, Phadia 250, ThermoScientific. Normal range 0-100 kUA Cut-off 0.10 kUA/L. BMI: Body mass index; NSAID: Nonsteroidal antiinflammatory drug; FEV1: Forced expiratory volume in one second.

also cases of mastocytosis that do not^[11]. In the presence of a single episode of anaphylaxis and with no c-KIT mutation detectable, we chose not to perform a bone marrow biopsy and to monitor our patient over time according to the REMA indications. The REMA group has proposed a scoring model to predict the presence of clonal mast cells in patients with history of anaphylaxis without skin mastocytosis, before performing a bone marrow study. Our patient had a score of 1, which indicated a low probability of clonal mast-cell activation disorder^[5].

Considering the whole clinical picture and the laboratory outcomes, the persistence of elevated ST and the lack of anaphylaxis recurrences after suspending the culprit drug we felt the diagnosis consistent with EIAN in a patient with a possible MCAS.

The main limitations in the diagnostic work-up were the lack of information about the pharmacokinetics of Shilajit and the refusal of the patient to undergo to an oral challenge with the drug. Nevertheless, the occurrence of urticaria immediately after the increase in Shilajit dose and anaphylaxis in association with well-known triggers brought us to consider Shilajit as a key cofactor for anaphylaxis. Data from the literature suggest that augmenting factors take place in more than 30% of occurrence of anaphylaxis, so physicians have to investigate during anamnesis about cofactors^[12].

This case is the first example reported of a CAM drug potentially eliciting anaphylaxis. Thus, because the consumption of these drugs is increasing in Western countries, Shilajit might be regarded as a potential cofactor, especially in people with features of mast-cells related disorders.

CONCLUSION

CAM drugs can potentially elicit anaphylaxis. In case of EIAN it is mandatory to investigate the presence of mast cell disorders. More studies are necessary about pharmacokinetics and pharmacodynamics of CAM drugs

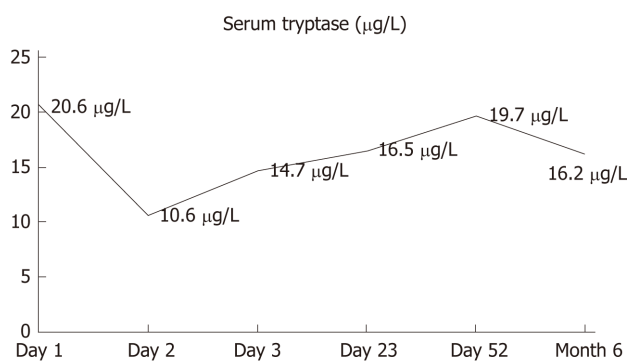

Figure 1 Evolution of serum tryptase.

REFERENCES

- 1 **Muraro A**, Roberts G, Worm M, Bilò MB, Brockow K, Fernández Rivas M, Santos AF, Zolkipli ZQ, Bellou A, Beyer K, Bindslev-Jensen C, Cardona V, Clark AT, Demoly P, Dubois AE, DunnGalvin A, Eigenmann P, Halken S, Harada L, Lack G, Jutel M, Niggemann B, Ruëff F, Timmermans F, Vlieg-Boerstra BJ, Werfel T, Dhami S, Panesar S, Akdis CA, Sheikh A; EAACI Food Allergy and Anaphylaxis Guidelines Group. Anaphylaxis: guidelines from the European Academy of Allergy and Clinical Immunology. *Allergy* 2014; **69**: 1026-1045 [PMID: 24909803 DOI: 10.1111/all.12437]
- 2 **Ansley L**, Bonini M, Delgado L, Del Giacco S, Du Toit G, Khaitov M, Kurowski M, Hull JH, Moreira A, Robson-Ansley PJ. Pathophysiological mechanisms of exercise-induced anaphylaxis: an EAACI position statement. *Allergy* 2015; **70**: 1212-1221 [PMID: 26100553 DOI: 10.1111/all.12677]
- 3 **Onnes MC**, Tanno LK, Elberink JN. Mast Cell Clonal Disorders: Classification, Diagnosis and Management. *Curr Treat Options Allergy* 2016; **3**: 453-464 [PMID: 27942432 DOI: 10.1007/s40521-016-0103-3]
- 4 **Wilson E**, Rajamanickam GV, Dubey GP, Klose P, Musial F, Saha FJ, Rampp T, Michalsen A, Dobos GJ. Review on shilajit used in traditional Indian medicine. *J Ethnopharmacol* 2011; **136**: 1-9 [PMID: 21530631 DOI: 10.1016/j.jep.2011.04.033]
- 5 **Alvarez-Twose I**, González-de-Olano D, Sánchez-Muñoz L, Matito A, Jara-Acevedo M, Teodosio C, Garcia-Montero A, Morgado JM, Orfao A, Escibano L. Validation of the REMA score for predicting mast cell clonality and systemic mastocytosis in patients with systemic mast cell activation symptoms. *Int Arch Allergy Immunol* 2012; **157**: 275-280 [PMID: 22042301 DOI: 10.1159/000329856]
- 6 **Motojima H**, O Villareal M, Han J, Isoda H. Microarray analysis of immediate-type allergy in KU812 cells in response to fulvic acid. *Cytotechnology* 2011; **63**: 181-190 [PMID: 21331654 DOI: 10.1007/s10616-010-9333-6]
- 7 **Agarwal SP**, Khanna R, Karmarkar R, Anwer MK, Khar RK. Shilajit: a review. *Phytother Res* 2007; **21**: 401-405 [PMID: 17295385 DOI: 10.1002/ptr.2100]
- 8 **Bielory L**. Complementary and Alternative Medicine in Allergy-Immunology: More Information is Needed. *J Allergy Clin Immunol Pract* 2018; **6**: 99-100 [PMID: 29310770 DOI: 10.1016/j.jaip.2017.09.024]
- 9 **Akin C**. Mast cell activation syndromes presenting as anaphylaxis. *Immunol Allergy Clin North Am* 2015; **35**: 277-285 [PMID: 25841551 DOI: 10.1016/j.iac.2015.01.010]
- 10 **Nwaru BI**, Dhami S, Sheikh A. Idiopathic Anaphylaxis. *Curr Treat Options Allergy* 2017; **4**: 312-319 [PMID: 28890861 DOI: 10.1007/s40521-017-0136-2]
- 11 **Kristensen T**, Vestergaard H, Møller MB. Improved detection of the KIT D816V mutation in patients with systemic mastocytosis using a quantitative and highly sensitive real-time qPCR assay. *J Mol Diagn* 2011; **13**: 180-188 [PMID: 21354053 DOI: 10.1016/j.jmoldx.2010.10.004]
- 12 **Muñoz-Cano R**, Pascal M, Araujo G, Goikoetxea MJ, Valero AL, Picado C, Bartra J. Mechanisms, Cofactors, and Augmenting Factors Involved in Anaphylaxis. *Front Immunol* 2017; **8**: 1193 [PMID: 29018449 DOI: 10.3389/fimmu.2017.01193]

P- Reviewer: Exbrayat JM, Moneim AA, Rangel-Corona R

S- Editor: Ji FF **L- Editor:** A **E- Editor:** Bian YN





Published By Baishideng Publishing Group Inc
7041 Koll Center Parkway, Suite 160, Pleasanton, CA 94566, USA
Telephone: +1-925-2238242
Fax: +1-925-2238243
E-mail: bpgoffice@wjgnet.com
Help Desk: <https://www.f6publishing.com/helpdesk>
<https://www.wjgnet.com>

