

World Journal of *Gastrointestinal Endoscopy*

World J Gastrointest Endosc 2024 October 16; 16(10): 545-580



ORIGINAL ARTICLE**Retrospective Study**

- 545 Endoscopic “calabash” ligation and resection for small gastric mesenchymal tumors

Lin XM, Peng YM, Zeng HT, Yang JX, Xu ZL

Prospective Study

- 557 Gastric fundoplication with endoscopic technique: A novel approach for gastroesophageal reflux disease treatment

Gadour E, Hoff AC

META-ANALYSIS

- 566 Safety and efficacy of peroral endoscopic myotomy for treating achalasia in pediatric and geriatric patients: A meta-analysis

Pu XX, Huang S, Zhong CY, Wang X, Fu SF, Lv YQ, Zou K, Lü MH, Peng Y, Tang XW

ABOUT COVER

Editorial Board Member of *World Journal of Gastrointestinal Endoscopy*, Takashi Murakami, MD, PhD, Associate Professor, Department of Gastroenterology, Juntendo University School of Medicine, Tokyo 113-8421, Japan. t-murakm@juntendo.ac.jp

AIMS AND SCOPE

The primary aim of *World Journal of Gastrointestinal Endoscopy* (WJGE, *World J Gastrointest Endosc*) is to provide scholars and readers from various fields of gastrointestinal endoscopy with a platform to publish high-quality basic and clinical research articles and communicate their research findings online.

WJGE mainly publishes articles reporting research results and findings obtained in the field of gastrointestinal endoscopy and covering a wide range of topics including capsule endoscopy, colonoscopy, double-balloon enteroscopy, duodenoscopy, endoscopic retrograde cholangiopancreatography, endosonography, esophagoscopy, gastrointestinal endoscopy, gastroscopy, laparoscopy, natural orifice endoscopic surgery, proctoscopy, and sigmoidoscopy.

INDEXING/ABSTRACTING

The WJGE is now abstracted and indexed in Emerging Sources Citation Index (Web of Science), PubMed, PubMed Central, Reference Citation Analysis, China Science and Technology Journal Database, and Superstar Journals Database. The 2024 Edition of Journal Citation Reports® cites the 2023 journal impact factor (JIF) for WJGE as 1.4; JIF without journal self cites: 1.4; 5-year JIF: 1.7; JIF Rank: 111/143 in gastroenterology and hepatology; JIF Quartile: Q4; and 5-year JIF Quartile: Q4.

RESPONSIBLE EDITORS FOR THIS ISSUE

Production Editor: Yi-Xuan Cai; Production Department Director: Xu Guo; Cover Editor: Jia-Ping Yan.

NAME OF JOURNAL

World Journal of Gastrointestinal Endoscopy

ISSN

ISSN 1948-5190 (online)

LAUNCH DATE

October 15, 2009

FREQUENCY

Monthly

EDITORS-IN-CHIEF

Bing Hu, JooYoung Cho

EDITORIAL BOARD MEMBERS

<https://www.wjgnet.com/1948-5190/editorialboard.htm>

PUBLICATION DATE

October 16, 2024

COPYRIGHT

© 2024 Baishideng Publishing Group Inc

PUBLISHING PARTNER

Digestive Endoscopy Center of West China Hospital, SCU

INSTRUCTIONS TO AUTHORS

<https://www.wjgnet.com/bpg/gerinfo/204>

GUIDELINES FOR ETHICS DOCUMENTS

<https://www.wjgnet.com/bpg/GerInfo/287>

GUIDELINES FOR NON-NATIVE SPEAKERS OF ENGLISH

<https://www.wjgnet.com/bpg/gerinfo/240>

PUBLICATION ETHICS

<https://www.wjgnet.com/bpg/GerInfo/288>

PUBLICATION MISCONDUCT

<https://www.wjgnet.com/bpg/gerinfo/208>

ARTICLE PROCESSING CHARGE

<https://www.wjgnet.com/bpg/gerinfo/242>

STEPS FOR SUBMITTING MANUSCRIPTS

<https://www.wjgnet.com/bpg/GerInfo/239>

ONLINE SUBMISSION

<https://www.f6publishing.com>

PUBLISHING PARTNER's OFFICIAL WEBSITE

<http://www.cd120.com/index.html>



Prospective Study

Gastric fundoplication with endoscopic technique: A novel approach for gastroesophageal reflux disease treatment

Eyad Gadour, Anna Carolina Hoff

Specialty type: Medicine, research and experimental

Provenance and peer review: Unsolicited article; Externally peer reviewed.

Peer-review model: Single blind

Peer-review report's classification

Scientific Quality: Grade B

Novelty: Grade B

Creativity or Innovation: Grade B

Scientific Significance: Grade B

P-Reviewer: Aghayeva S

Received: July 19, 2024

Revised: September 10, 2024

Accepted: September 19, 2024

Published online: October 16, 2024

Processing time: 87 Days and 22.4 Hours



Eyad Gadour, Department of Gastroenterology and Hepatology, King Abdulaziz Hospital-National Guard, Ahsa 31982, Saudi Arabia

Eyad Gadour, Internal Medicine, Zamzam University College, School of Medicine, Khartoum 11113, Sudan

Anna Carolina Hoff, Bariatric Endoscopy, Angioskope Clinic, São José dos Campos 12243-680, São Paulo, Brazil

Corresponding author: Eyad Gadour, CCST, Doctor, FACP, FRCP, FRCPE, MBBS, MRCP, MSc, Associate Professor, Consultant Physician-Scientist, Department of Gastroenterology and Hepatology, King Abdulaziz Hospital-National Guard, King Abdullah Military City, Al Mubarraz, Ahsa 31982, Saudi Arabia. eyadgadour@doctors.org.uk

Abstract

BACKGROUND

Gastric fundoplication with endoscopic technique (GFET) is an innovative approach to managing gastroesophageal reflux disease (GERD). This minimally invasive procedure utilizes the GEN-2 Apollo endosuture device and Olympus H2T180 gastroscope to perform partial fundoplication by strategically placing Prolene 2-0 sutures at the 11, 7, 5, 1, and 3 o'clock positions around the gastroesophageal junction.

AIM

To evaluate whether GFET enhances the lower esophageal sphincter function by creating comprehensive plication to improve the barrier against reflux.

METHODS

This single-center prospective study included patients undergoing GFET. Before beginning GFET, pH metrics and subsequent manometric measurements were obtained. An analysis of variance was performed to determine statistically significant differences between quality of life (QOL) and DeMeester scores at the time of the procedure and 6 and 12 months postoperatively. Pearson's χ^2 test was performed to identify statistically significant differences between categorical variables at the time of the procedure and 6 and 12 months postoperatively.

RESULTS

Eighteen participants were enrolled (11 males and 7 females; mean age, 35 years).

More than 70% had an initial Hill grade of IIB. One adverse event was recorded after the procedure. One patient underwent valve reinforcement at 12 months. The mean QOL score was markedly higher at the time of the procedure (39.9 ± 4.0) compared to those at 6 and 12 months postoperatively ($P < 0.001$). Scores at 12 months were slightly higher than those at 6 months. The highest mean QOL score was observed at the time of the procedure, followed by those at 6 and 12 months postoperatively ($P < 0.001$). A similar trend was noted for the mean DeMeester scores ($P < 0.001$).

CONCLUSION

GFET is a minimally invasive alternative to traditional surgical interventions and endoscopic techniques for managing GERD. Further research is warranted to validate its long-term efficacy and effectiveness over existing treatments.

Key Words: Gastric fundoplication with endoscopic technique; Gastroesophageal reflux disease; Therapeutic endoscopy

©The Author(s) 2024. Published by Baishideng Publishing Group Inc. All rights reserved.

Core Tip: Gastric fundoplication with endoscopic technique (GFET) is an innovative and minimally invasive method of treating gastroesophageal reflux disease (GERD). This procedure uses the GEN-2 Apollo endosuture device and Olympus H2T180 gastroscope and involves placing sutures around the gastroesophageal junction to strengthen the lower esophageal sphincter. This technique aims to reduce reflux without surgery. Most patients experienced significant improvements in their quality of life and GERD symptoms over the course of 12 months. GFET is associated with minimal side effects; therefore, it appears to be a promising and safe option for GERD management.

Citation: Gadour E, Hoff AC. Gastric fundoplication with endoscopic technique: A novel approach for gastroesophageal reflux disease treatment. *World J Gastrointest Endosc* 2024; 16(10): 557-565

URL: <https://www.wjgnet.com/1948-5190/full/v16/i10/557.htm>

DOI: <https://dx.doi.org/10.4253/wjge.v16.i10.557>

INTRODUCTION

Gastroesophageal reflux disease (GERD), commonly referred to as heartburn, occurs when the lower esophageal sphincter (LES) transiently relaxes, thus allowing gastric contents to flow into the esophagus[1]. This condition can progress to pathological GERD and significantly affect the quality of life (QOL) by causing sleep disturbances, recurrent aspirations, persistent chronic coughing, acid reflux, and severe epigastric pain[1,2]. In older children and adults, GERD can lead to complications such as stenosis and Barrett's esophagus. Although several foods and drinks have been associated with GERD, large amounts of fatty and spicy foods, as well as chocolate, are mainly associated with GERD[3]. The etiology of pathologic GERD has been associated with congenital malformations of the gastroenteric anatomy, such as esophageal atresia, diaphragmatic hernia, hiatal hernia, and upside-down stomach[1]. Several risk factors are associated with GERD, including age[4], smoking[5], obesity[6,7], and drug-related and stress-related factors.

Globally, the incidence of GERD among the general population is more than 20%, and this incidence is increasing[8,9]. Fortunately, several therapeutic interventions for GERD are available, including lifestyle modifications, pharmacological treatments, and surgical and endoscopic techniques. However, the application of these interventions relies on several factors such as disease severity, patient preferences, and the response to the initial interventions. Conservative and non-invasive interventions, such as lifestyle modifications and proton pump inhibitors (PPIs), are usually preferred and are effective in most cases[1,10,11].

Conventionally, surgical interventions such as laparoscopic Nissen fundoplication have been the gold standard intervention for GERD[12]. Despite the effectiveness of this technique, surgery is significantly invasive, and several unwanted consequences that are largely attributable to overcorrection of the reflux mechanism, such as bloating and belching difficulties, can occur; therefore, laparoscopic surgery is unappealing to many patients[12,13]. Consequently, further attention has been focused on the invention and optimization of alternative interventions, resulting in the development of several endoscopic procedures such as transoral incisionless fundoplication (TIF) and the GERDX™ procedure[14]. Additionally, the Stretta procedure, which involves radiofrequency and endoscopic techniques, has been proposed[15].

Endoscopic techniques have several advantages, including minimal invasion, reduced pain, reduced length of stay in the hospital, and less susceptibility to complications such as infections and incisional hernias[16-18]. Therefore, we present evaluated patients who had undergone gastric fundoplication with endoscopic technique (GFET), which is an endoscopic method that involves suture placement at the 1, 3, 5, 7, and 11 o'clock positions of the fundus (Figures 1 and 2) and is similar to the GERDX™ procedure.



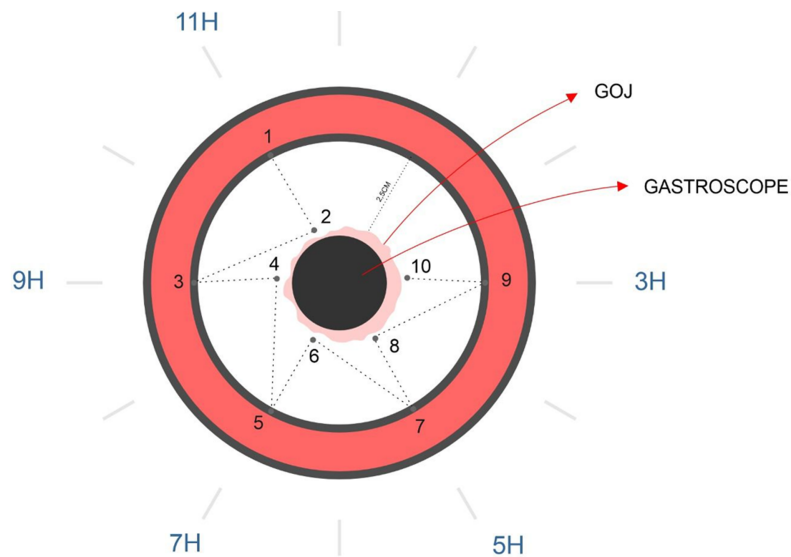

GIF-2TH180 (12,2MM)

Figure 1 Diagram of suture placement in the fundus at the 1, 3, 5, 7, and 11 o'clock positions.

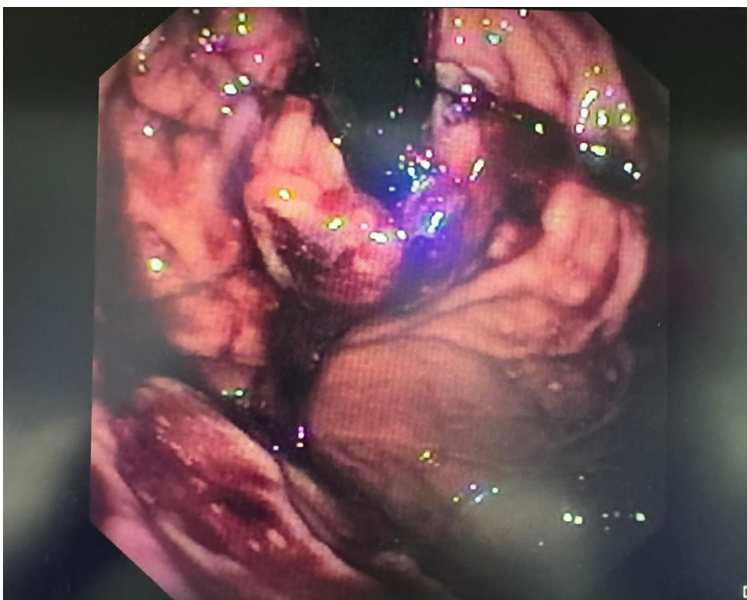

Figure 2 Endoscopic view after the placement of sutures in the fundus at 1, 3, 5, 7, and 11 o'clock positions.

The placement of sutures at the 1, 3, 5, 7, and 11 o'clock positions is hypothesized to create comprehensive and circumferential plication, enhance the pressure barrier at the LES, and prevent reflux more effectively than the traditional and existing endoscopic methods. This minimally invasive approach reduces the risk of infection, postoperative pain, and the hospital stay associated with open or laparoscopic surgery. By optimizing suture placement, we aimed to more effectively improve symptom relief and reduce the incidence of heartburn, regurgitation, and other GERD-related symptoms. More robust plication is also expected to minimize complications, such as slippage or loosening sutures, thus providing durable and long-lasting treatment. This endoscopic approach aligns with patient preferences for less invasive treatments, provides quicker recovery, allows fewer lifestyle disruptions, and requires fewer repeat procedures and long-term medications, thereby significantly enhancing the QOL. To evaluate whether GFET enhances the LES function by creating comprehensive plication to improve the barrier against reflux.

MATERIALS AND METHODS

Study design and ethical approval

This single-center prospective study was conducted in Brazil between July 2023 and July 2024. Ethical approval for the study was received and, the study was registered under Angioscope number AN00172-3.

Patients

Thirty patients were recruited for this study. All patients were older than 18 years (mean age, 35.4 ± 5.4 years). Four patients were absent at the start of the study; therefore, they were excluded. Twenty-six patients were enrolled in the study. All patients signed consent forms before the study commenced. Unfortunately, eight patients were lost during follow-up, primarily because they refused to undergo repeated manometric tests. The same endoscopist previously examined all patients.

Before beginning GFET, pH metrics and subsequent manometric measurements were obtained using 36-channel high-resolution impedance spectrometry (ALACER-Multiplex). Before the procedure, endoscopy was performed to rule out unexpected anatomical abnormalities. No hiatal hernias or allergic reactions to medications were observed during the study. Participants included in the trial did not have a history of anti-reflux surgery.

Gastric fundoplication with an endoscopic technique

GFET was performed using the GEN-2 Apollo endosuture device and Olympus H2T180 gastroscope. An initial endoscopy was performed to map and identify anatomical structures before beginning the procedure. All patients were placed under general anesthesia, and ample lubrication was applied to the gastroscope and working channel. The gastroscope was advanced through the oropharynx into the esophagus and stomach. A jaw thrust maneuver was used to facilitate the passage of the endosuture device and gastroscope through the esophagus. Upon reaching the stomach, both devices were independently retroflexed under direct vision. The Apollo endosuture device was rotated to the 11 o'clock position and slightly opened, and the helical retractor was advanced into the gastroesophageal junction (GOJ) on the esophageal side. With traction applied on the helical retractor, the Apollo endosuture was closed, and Prolene 2-0 sutures were placed to attach the fundus to the esophagus. Four additional sutures were placed at this location. The helical retractor was then detached, and the endosuture device was rotated to the 7, 1, and 3 o'clock positions, where four sutures were placed at each position, creating 2- to 3-cm partial fundoplication. The devices were then straightened and removed under direct visualization. The TIF procedure inspired the feasibility principle, which aimed to mimic the same valve using a similar device but with the use of Prolene 2-0 full-thickness sutures instead of plastic clips. All cinching was performed in retroflexion using the Olympus H2T180 gastroscope and GEN-2 Apollo endosuture to assess the valve. After GFET, the Apollo GEN-2 device was detached and upper endoscopy with the Olympus H2T180 device was conducted to assess the valve. No difficulties were observed at the GOJ. In accordance with the same protocol used during TIF, a vascular surgeon was always present in the operating room to provide assistance in case adverse events occurred.

Medication and diet

During the procedure, second-generation cephalosporin, a β -lactam antimicrobial, was used to counter any possible infections. Subsequently, paracetamol was administered for pain. Patients were administered 1 g of sucralfate and 40 mg of Vonoprazan twice daily during the first 2 weeks after the procedure. During the first week after the procedure, a liquid normocaloric diet enriched with proteins. During the second week after the procedure, a liquid diet was allowed. During the third week after the procedure, a soft diet was introduced. During the fourth week after the procedure, a regular diet was allowed.

Statistical analysis and QOL assessment

Data were recorded using Microsoft Excel (Redmond, WA, United States) and analyzed using SPSS version 27 (IBM Corp., Armonk, NY, United States). Categorical variables are presented as frequencies and percentages, whereas continuous variables (including age and QOL scores) are presented as means with standard deviations. An analysis of variance was performed to identify statistically significant differences between the QOL and DeMeester scores at the time of the procedure and 6 and 12 months postoperatively. Pearson's χ^2 test was performed to identify statistically significant differences between categorical variables (QOL, GERD at the time of endoscopy, and use of anti-GERD medications) recorded at the time of the procedure and 6 and 12 months postoperative. $P < 0.05$ was considered statistically significant for all analyses.

RESULTS

Patient characteristics

Eighteen participants were enrolled in the study (11 males and 7 female patients). Their mean age was 35 years, and over 70% of the participants had an initial Hill grade of IIb. Only one adverse event was recorded following the procedure (oozing at the 11 o'clock position). Only one patient underwent valve reinforcement at 12 months (Table 1).

Table 1 Patient characteristics, *n* (%)

Characteristic	Value
Sex	
Male	11 (61.1)
Female	7 (38.9)
Age, years (mean \pm SD)	35.4 \pm 5.4
Initial Hill grade	
IIa	4 (22.2)
IIb	14 (77.8)
Adverse events	1 (5.6)
Valve reinforcement at 12 months postoperatively	1 (5.6)

Acid reflux scores and QOL

A comparison of GERD-related QOL scores at the time of the procedure and those at 6 and 12 months postoperatively revealed that the mean QOL score at the time of procedure (39.9 ± 4.0) was markedly higher than those at 6 and 12 months postoperatively ($P < 0.001$) (Table 2). However, the scores at 12 months were slightly higher than those at 6 months postoperatively (Figure 3A). A comparison of the QOL scores revealed that the mean score was highest at the time of the procedure, followed by those at 6 and 12 months postoperatively ($P < 0.001$) (Figure 3B). A similar trend was noted for the mean DeMeester scores ($P < 0.001$) (Figure 3C; Table 2).

QOL

A comparison of GERD-related QOL at the time of the procedure and 6 and 12 months postoperatively revealed that patient satisfaction was increased at 6 and 12 months postoperatively ($P < 0.001$). All patients were dissatisfied at the time of the procedure; however, no patients were dissatisfied at 6 and 12 months (Figure 4; Table 3).

Efficacy of treatment

An evaluation of the treatment efficacy of GFET revealed that GERD was detected in 13 patients at the time of the procedure, in 3 patients at 6 months postoperatively, and in 1 patient at 12 months postoperatively. This decline in GERD detection was statistically significant ($P < 0.001$) (Figure 5A). At the time of the procedure, all patients were using anti-GERD medications; however, only three and one patients were using anti-GERD medications at 6 months and 12 months postoperatively, respectively (Figure 5B). This decline in anti-GERD medication use was also statistically significant ($P < 0.001$) (Table 4).

DISCUSSION

In this study, we assessed the efficacy of GFET. Our findings demonstrated significant improvements in patient outcomes, comparable to those achieved with TIF and the GERDXTM procedure. GFET resulted in marked improvements in GERD-related QOL scores. Substantial reductions in the mean QOL scores at 6 and 12 months postoperatively were observed. These improvements were statistically significant and aligned with the positive outcomes associated with TIF and the GERDXTM procedure, which are known for their ability to enhance QOL and symptom relief[19]. However, the application of the GERDXTM procedure is limited, as it has only been used in two studies by Weitzendorfer *et al*[20] and Weitzendorfer *et al*[21] and a prospective clinical trial by Tschoner *et al*[22].

Furthermore, GFET resulted in a notable reduction in GERD symptoms. Endoscopic detection of GERD decreased significantly, from 13 patients at the time of the procedure to 1 patient at 12 months postoperatively. This trend is consistent with the efficacy of TIF and the GERDXTM procedures, which significantly reduced GERD symptoms and esophageal acid exposure[14,20].

A comparison of GFET and the GERDXTM procedure revealed that both procedures involve strategic placement of sutures around the GOJ to create a stronger and more circumferential pressure barrier than those in other procedures. However, GFET uses Prolene 2-0 sutures placed at specific positions, thus potentially offering enhanced durability and effectiveness through full-thickness sutures, whereas GERDXTM uses a similar but distinct endoscopic suturing system [22]. The outcomes of our study suggest that GFET may offer comparable, if not superior, long-term symptom relief and durability. Moreover, a comparison between GFET and TIF revealed notable differences, including the use of Prolene 2-0 sutures in GFET *vs* the use of plastic fasteners in TIF[14]. Both techniques aim to create partial fundoplication, but the use of full-thickness sutures with GFET may provide more robust attachment and longer-lasting results[23].

This study indicated that GFET significantly improves QOL and reduces GERD symptoms and medication use, thus paralleling the positive outcomes reported for TIF. The minimally invasive nature and favorable safety profile of GFET, with low complication rates and only one adverse event recorded, are consistent with the outcomes reported for both TIF

Table 2 Comparison of quality of life and DeMeester scores at the time of the procedure and 6 and 12 months postoperatively				
Score	At the time of the procedure	6 months	12 months	P value
GERD-related QOL (50)	39.9 ± 4.0	8.4 ± 4.7	8.7 ± 5.0	< 0.001
GERD-related QOL (30)	21.8 ± 2.2	2.9 ± 3.3	2.5 ± 2.7	< 0.001
DeMeester	27.0 ± 6.5	10.6 ± 2.5	9.6 ± 2.4	< 0.001

GERD: Gastroesophageal reflux disease; QOL: Quality of life.

Table 3 Comparison of gastroesophageal reflux disease -related quality of life at the time of the procedure and 6 and 12 months postoperatively				
Assessment, n	At the time of the procedure	6 months	12 months	P value
Satisfied	0	17	17	< 0.001
Neutral	2	1	1	
Dissatisfied	16	0	0	

Table 4 Treatment efficacy with gastric fundoplication with an endoscopic technique				
Characteristic, n	At the time of the procedure	6 months	12 months	P value
GERD during endoscopy	13	3	1	< 0.001
Anti-GERD medications	18	3	1	< 0.001

GERD: Gastroesophageal reflux disease.

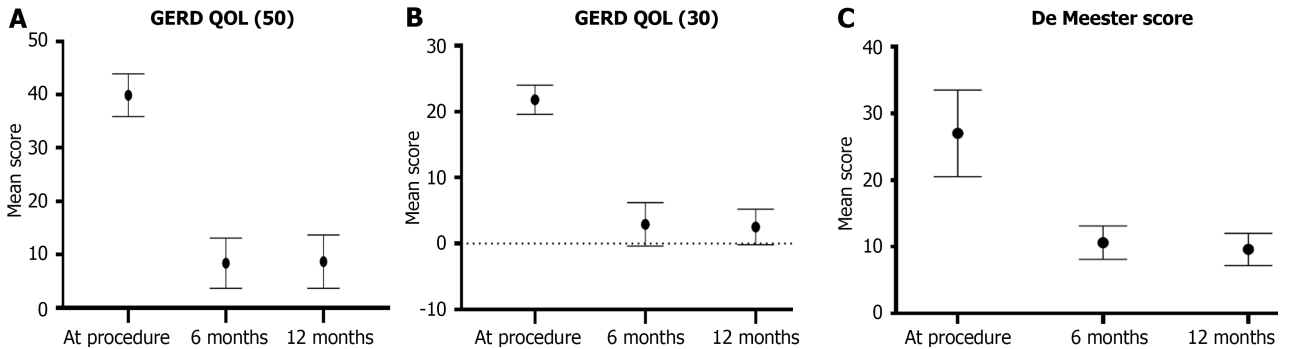

Figure 3 Comparisons of gastroesophageal reflux disease-related quality of life and DeMeester scores at the time of the procedure, 6 months and 12 months after the procedure. A: Mean gastroesophageal reflux disease (GERD)-related quality of life (QOL) (50) score at the time of the procedure, 6 and 12 months postoperatively; B: Mean GERD-related QOL (30) score was highest at the time of the procedure, followed by those at 6 and 12 months postoperatively ($P < 0.001$); C: Mean DeMeester score was highest at the time of the procedure, followed by those at 6 and 12 months postoperatively ($P < 0.001$). GERD: Gastroesophageal reflux disease; QOL: Quality of life.

the GERDX™ procedure[22].

Additionally, GFET led to a substantial decrease in the use of anti-GERD medications. All patients used these medications at the time of the procedure; however, only one patient continued using the medications at 12 months postoperatively. This reduction in medication use is similar to that observed with TIF. Patients who underwent TIF often experience reduced dependence on PPIs and other GERD treatments postoperatively[19]. However, a study by Ebright *et al*[19] found that only 63% of patients discontinued PPIs. Seven cases of grade 2 complications and one grade 3 complication were identified after TIF; however, we observed only one case of complication with GFET[19].

GFET appears to be a viable and effective alternative to existing endoscopic treatment methods for GERD because it allows significant improvements in patient outcomes and is minimally invasive. Further long-term studies are recommended to validate these findings and explore the potential advantages of GFET over TIF and the GERDX™ procedure.

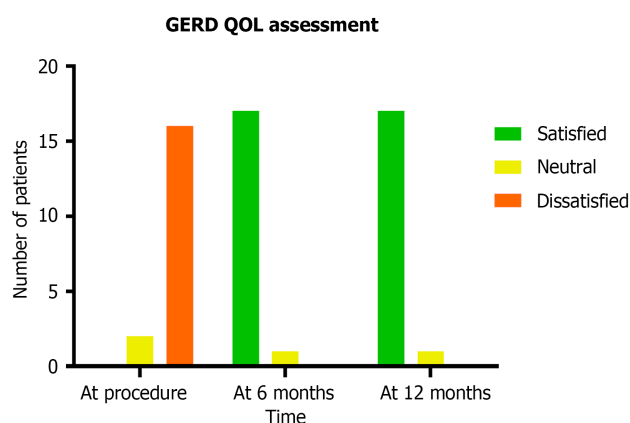

Figure 4 Gastroesophageal reflux disease -related quality of life at the time of the procedure and 6 and 12 months postoperatively ($P < 0.001$). GERD: Gastroesophageal reflux disease; QOL: Quality of life.

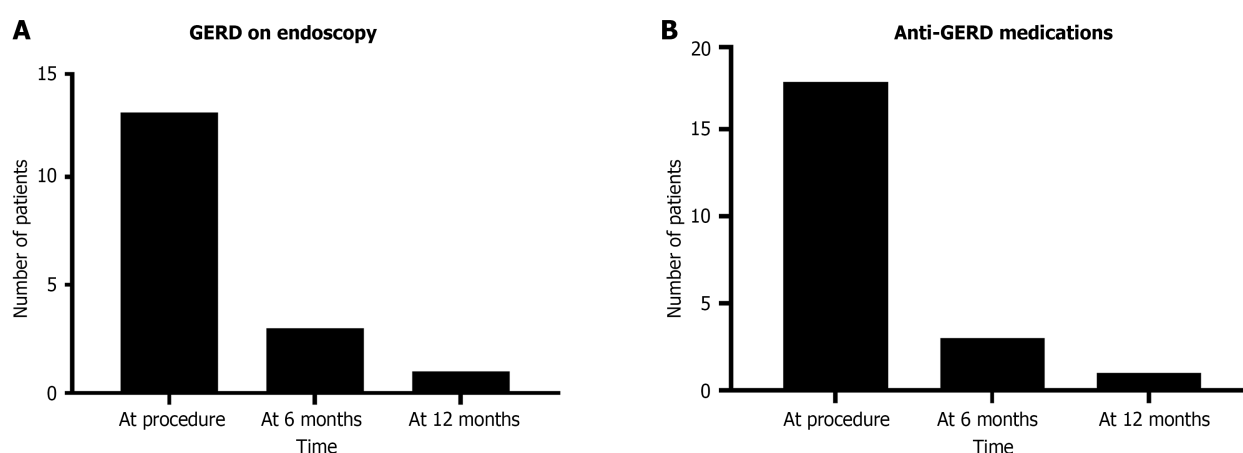

Figure 5 The detection of gastroesophageal reflux disease endoscopically and the use of anti-gastroesophageal reflux disease medications during the study period. A: Decline in gastroesophageal reflux disease (GERD) detection endoscopically was statistically significant ($P < 0.001$); B: Decline in anti-GERD medication use was statistically significant ($P < 0.001$). GERD: Gastroesophageal reflux disease.

Limitations

Despite these positive outcomes, this study had some limitations. The small sample size and single-center design may have affected the generalizability of the results.

CONCLUSION

GFET, which utilizes the GEN-2 Apollo endosuture device and specific suture placement, significantly improved GERD-related QOL, reduced GERD symptoms, and decreased the need for anti-GERD medications. These results suggest that GFET is a viable and minimally invasive option for managing GERD, offering substantial benefits over traditional surgical and endoscopic methods. Multicenter studies involving larger populations and long-term follow-up are necessary to confirm these findings and optimize the technique.

FOOTNOTES

Author contributions: Gadour E and Hoff AC contributed to conceptualization, resources; Hoff AC contributed to case selection, contesting and performing the procedures; Gadour E contributed to analysing the results, writing, reviewing and editing the final manuscript; Gadour E contributed to supervision; Hoff AC contributed to project administration. All authors read and agreed to the published version of the manuscript.

Institutional review board statement: The study was reviewed and approved by the Clinical Trial Ethical Committee of Clínica Angioskope Review Board and approved it. AN00172-3 in May 2023.

Clinical trial registration statement: This study is registered at Clínica Angioskope. The registration identification number is AN00172-3.

Informed consent statement: All study participants, or their legal guardian, provided informed written consent prior to study enrollment.

Conflict-of-interest statement: The authors declare that they have no conflict of interest.

Data sharing statement: No additional data are available.

CONSORT 2010 statement: The authors have read the CONSORT 2010 statement, and the manuscript was prepared and revised according to the CONSORT 2010 statement.

Open-Access: This article is an open-access article that was selected by an in-house editor and fully peer-reviewed by external reviewers. It is distributed in accordance with the Creative Commons Attribution NonCommercial (CC BY-NC 4.0) license, which permits others to distribute, remix, adapt, build upon this work non-commercially, and license their derivative works on different terms, provided the original work is properly cited and the use is non-commercial. See: <https://creativecommons.org/licenses/by-nc/4.0/>

Country of origin: Saudi Arabia

ORCID number: Eyad Gadour 0000-0001-5087-1611; Anna Carolina Hoff 0000-0002-7058-6321.

Corresponding Author's Membership in Professional Societies: British Society of Gastroenterology, No. BSG64346; American Society for Gastrointestinal Endoscopy, No. 207446; United European Gastroenterology.

S-Editor: Qu XL

L-Editor: A

P-Editor: Cai YX

REFERENCES

- Höllerwarth ME, Solari V. Gastroesophageal Reflux Disease. Pediatric Surgery. Switzerland: Springer Cham, 2023 [DOI: 10.1007/978-3-030-81488-5_58]
- Zhang D, Liu S, Li Z, Wang R. Global, regional and national burden of gastroesophageal reflux disease, 1990-2019: update from the GBD 2019 study. *Ann Med* 2022; **54**: 1372-1384 [PMID: 35579516 DOI: 10.1080/07853890.2022.2074535]
- Chatila AT, Nguyen MTT, Krill T, Roark R, Bilal M, Reep G. Natural history, pathophysiology and evaluation of gastroesophageal reflux disease. *Dis Mon* 2020; **66**: 100848 [PMID: 30803725 DOI: 10.1016/j.disamonth.2019.02.001]
- Wang JH, Luo JY, Dong L, Gong J, Tong M. Epidemiology of gastroesophageal reflux disease: a general population-based study in Xi'an of Northwest China. *World J Gastroenterol* 2004; **10**: 1647-1651 [PMID: 15162542 DOI: 10.3748/wjg.v10.i11.1647]
- Watanabe Y, Fujiwara Y, Shiba M, Watanabe T, Tominaga K, Oshitani N, Matsumoto T, Nishikawa H, Higuchi K, Arakawa T. Cigarette smoking and alcohol consumption associated with gastro-oesophageal reflux disease in Japanese men. *Scand J Gastroenterol* 2003; **38**: 807-811 [PMID: 12940431 DOI: 10.1080/00365520310004506]
- De Giorgi F, Palmiero M, Esposito I, Mosca F, Cuomo R. Pathophysiology of gastro-oesophageal reflux disease. *Acta Otorhinolaryngol Ital* 2006; **26**: 241-246 [PMID: 17345925]
- El-Serag H. The association between obesity and GERD: a review of the epidemiological evidence. *Dig Dis Sci* 2008; **53**: 2307-2312 [PMID: 18651221 DOI: 10.1007/s10620-008-0413-9]
- Newberry C, Lynch K. The role of diet in the development and management of gastroesophageal reflux disease: why we feel the burn. *J Thorac Dis* 2019; **11**: S1594-S1601 [PMID: 31489226 DOI: 10.21037/jtd.2019.06.42]
- Lei WY, Vaezi MF, Naik RD, Chen CL. Mucosal impedance testing: A new diagnostic testing in gastroesophageal reflux disease. *J Formos Med Assoc* 2020; **119**: 1575-1580 [PMID: 31542333 DOI: 10.1016/j.jfma.2019.08.007]
- Ahmed A, Clarke JO. Proton Pump Inhibitors (PPI). In: StatPearls [Internet]. Treasure Island (FL): StatPearls Publishing, 2024 [PMID: 32491317]
- Ness-Jensen E, Hveem K, El-Serag H, Lagergren J. Lifestyle Intervention in Gastroesophageal Reflux Disease. *Clin Gastroenterol Hepatol* 2016; **14**: 175-82.e1 [PMID: 25956834 DOI: 10.1016/j.cgh.2015.04.176]
- Lundell L. Complications after anti-reflux surgery. *Best Pract Res Clin Gastroenterol* 2004; **18**: 935-945 [PMID: 15494287 DOI: 10.1016/j.bpg.2004.08.004]
- Tian ZC, Wang B, Shan CX, Zhang W, Jiang DZ, Qiu M. A Meta-Analysis of Randomized Controlled Trials to Compare Long-Term Outcomes of Nissen and Toupet Fundoplication for Gastroesophageal Reflux Disease. *PLoS One* 2015; **10**: e0127627 [PMID: 26121646 DOI: 10.1371/journal.pone.0127627]
- Fernando HC. Endoscopic fundoplication: patient selection and technique. *J Vis Surg* 2017; **3**: 121 [PMID: 29078681 DOI: 10.21037/jovs.2017.08.03]
- The Gastro Clinic. STRETTA Relief for Chronic GERD. Available from: <https://www.gastroclinic.com/technology/stretta/>
- Lopes G, Wu Y, Kudaba I, Kowalski D, Cho BC, Castro G, Sriramuninimit V, Bondarenko I, Kubota K, Lubiniecki GM, Zhang J, Kush DA, Mok T. Pembrolizumab (pembro) versus platinum-based chemotherapy (chemo) as first-line therapy for advanced/metastatic NSCLC with a PD-L1 tumor proportion score (TPS) $\geq 1\%$: Open-label, phase 3 KEYNOTE-042 study. *J Clin Oncol* 2018; **36**: LBA4-LBA4 [DOI: 10.1200/jco.2018.36.18_suppl.lba4]
- Akcelik A, Miller C, Bakhos C, Abbas A, Petrov R. Endoscopic interventions in the management of the gastroesophageal reflux: a narrative

- review. *Ann Esophagus* 2023; **6** [PMID: [37113384](#) DOI: [10.21037/aoe-21-52](#)]
- 18 **Lee DP**, Chang KJ. Endoscopic Management of GERD. *Dig Dis Sci* 2022; **67**: 1455-1468 [PMID: [35258754](#) DOI: [10.1007/s10620-022-07390-2](#)]
 - 19 **Ebright MI**, Sridhar P, Litle VR, Narsule CK, Daly BD, Fernando HC. Endoscopic Fundoplication: Effectiveness for Controlling Symptoms of Gastroesophageal Reflux Disease. *Innovations (Phila)* 2017; **12**: 180-185 [PMID: [28296655](#) DOI: [10.1097/IMI.0000000000000351](#)]
 - 20 **Weitzendorfer M**, Spaun GO, Antoniou SA, Witzel K, Emmanuel K, Koch OO. Clinical feasibility of a new full-thickness endoscopic plication device (GERDx™) for patients with GERD: results of a prospective trial. *Surg Endosc* 2018; **32**: 2541-2549 [PMID: [29602998](#) DOI: [10.1007/s00464-018-6153-9](#)]
 - 21 **Weitzendorfer M**, Spaun GO, Antoniou SA, Tschoner A, Schredl P, Emmanuel K, Koch OO. Interim Report of a Prospective Trial on the Clinical Efficiency of a New Full-thickness Endoscopic Plication Device for Patients With GERD: Impact of Changed Suture Material. *Surg Laparosc Endosc Percutan Tech* 2017; **27**: 163-169 [PMID: [28383316](#) DOI: [10.1097/SLE.0000000000000396](#)]
 - 22 **Tschoner A**, Punkenhofer P, Spaun G, Koch O, Fuegger R. 235 5-Year Follow-Up of a Prospective Clinical Trial of an Endoscopic Full-Thickness Plication Device (Gerdx™) for the Treatment of Gerd. *Diseases of the Esophagus* 2021; **34** [DOI: [10.1093/dote/doab052.235](#)]
 - 23 **Huang X**, Chen S, Zhao H, Zeng X, Lian J, Tseng Y, Chen J. Efficacy of transoral incisionless fundoplication (TIF) for the treatment of GERD: a systematic review with meta-analysis. *Surg Endosc* 2017; **31**: 1032-1044 [PMID: [27495332](#) DOI: [10.1007/s00464-016-5111-7](#)]



Published by **Baishideng Publishing Group Inc**
7041 Koll Center Parkway, Suite 160, Pleasanton, CA 94566, USA

Telephone: +1-925-3991568

E-mail: office@baishideng.com

Help Desk: <https://www.f6publishing.com/helpdesk>

<https://www.wjgnet.com>

