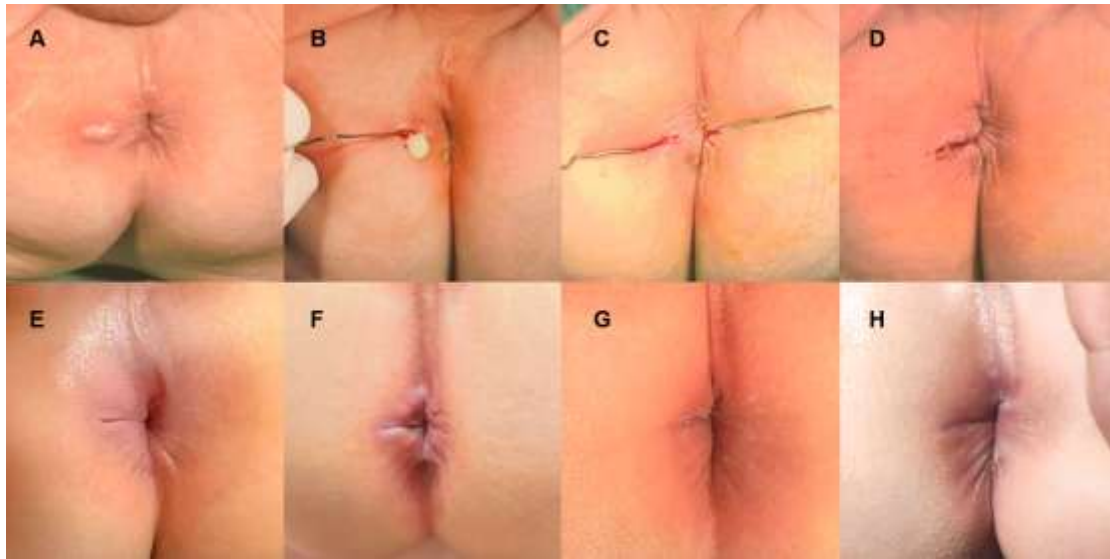




Supplementary Figure 1 Pictures of the fistulotomy process and postoperative recovery. A: Preoperative preparation; B and C: Fistula probing with a special pediatric probe; D: The fistula tract was fully exposed; E: 1 week postoperation; F: 2 weeks postoperation; G: 4 weeks postoperation; H: 6 weeks postoperation.