

World Journal of *Gastrointestinal Oncology*

World J Gastrointest Oncol 2024 June 15; 16(6): 2264-2866



EDITORIAL

- 2264 Dual primary gastric and colorectal cancer: The known hereditary causes and underlying mechanisms
Azer SA
- 2271 Application of *Fusobacterium nucleatum* as a biomarker in gastrointestinal malignancies
Yu LC, Li YP, Xin YM, Mao M, Pan YX, Qu YX, Luo ZD, Zhang Y, Zhang X
- 2284 T1 colorectal cancer management in the era of minimally invasive endoscopic resection
Jiang SX, Zarrin A, Shahidi N
- 2295 Mixed neuroendocrine and adenocarcinoma of gastrointestinal tract: A complex diagnosis and therapeutic challenge
Shenoy S
- 2300 Advancements in breath-based diagnostics for pancreatic cancer: Current insights and future perspectives
Tez M, Şahingöz E, Marth HF
- 2304 Colorectal cancer and dormant metastases: Put to sleep or destroy?
Senchukova MA

REVIEW

- 2318 Advances in targeted therapy for human epidermal growth factor receptor 2 positive in advanced gastric cancer
Jiang YK, Li W, Qiu YY, Yue M
- 2335 Research progress of ferroptosis regulating lipid peroxidation and metabolism in occurrence and development of primary liver cancer
Shu YJ, Lao B, Qiu YY
- 2350 Early monitoring values of oncogenic signalling molecules for hepatocellular carcinoma
Yao M, Fang RF, Xie Q, Xu M, Sai WL, Yao DF

MINIREVIEWS

- 2362 Therapeutic strategies targeting the epidermal growth factor receptor signaling pathway in metastatic colorectal cancer
Zhou Y, Wu S, Qu FJ
- 2380 Predicting the prognosis of hepatic arterial infusion chemotherapy in hepatocellular carcinoma
Wang QF, Li ZW, Zhou HF, Zhu KZ, Wang YJ, Wang YQ, Zhang YW

- 2394** Unraveling colorectal cancer prevention: The vitamin D - gut flora - immune system nexus

Zhan ZS, Zheng ZS, Shi J, Chen J, Wu SY, Zhang SY

ORIGINAL ARTICLE

Retrospective Cohort Study

- 2404** Unveiling the secrets of gastrointestinal mucous adenocarcinoma survival after surgery with artificial intelligence: A population-based study

Song J, Yan XX, Zhang FL, Lei YY, Ke ZY, Li F, Zhang K, He YQ, Li W, Li C, Pan YM

- 2419** Analysis of metabolic characteristics of metabolic syndrome in elderly patients with gastric cancer by non-targeted metabolomics

Zhang H, Shen WB, Chen L

Retrospective Study

- 2429** Predictive value of preoperative routine examination for the prognosis of patients with pT2N0M0 or pT3N0M0 colorectal cancer

Jing PF, Chen J, Yu ED, Miao CY

- 2439** Simplified liver imaging reporting and data system for the diagnosis of hepatocellular carcinoma on gadoxetic acid-enhanced magnetic resonance imaging

Lyu R, Hu WJ, Wang D, Wang J, Ye YB, Jia KF

- 2449** Efficacy comparison of fruquintinib, regorafenib monotherapy or plus programmed death-1 inhibitors for microsatellite stable metastatic colorectal cancer

An TQ, Qiu H, Zhou QB, Zong H, Hu S, Lian YG, Zhao RH

- 2463** Development of a diagnostic nomogram for alpha-fetoprotein-negative hepatocellular carcinoma based on serological biomarkers

He L, Zhang C, Liu LL, Huang LP, Lu WJ, Zhang YY, Zou DY, Wang YF, Zhang Q, Yang XL

- 2476** Drug-eluting bead transarterial chemoembolization as neoadjuvant therapy pre-liver transplantation for advanced-stage hepatocellular carcinoma

Ye ZD, Zhuang L, Song MC, Yang Z, Zhang W, Zhang JF, Cao GH

- 2487** Association between *Helicobacter pylori* infection, mismatch repair, HER2 and tumor-infiltrating lymphocytes in gastric cancer

Castaneda CA, Castillo M, Bernabe LA, Sanchez J, Fassan M, Tello K, Wistuba II, Chavez Passiuri I, Ruiz E, Sanchez J, Barreda F, Valdivia D, Bazan Y, Abad-Licham M, Mengoa C, Fuentes H, Montenegro P, Poquioma E, Alatrasta R, Flores CJ, Taxa L

- 2504** Impact of baseline hepatitis B virus viral load on the long-term prognosis of advanced hepatocellular carcinoma treated with immunotherapy

Pan D, Liu HN, Yao ZY, Chen XX, Li YQ, Zhu JJ, Han ZX, Qin XB

- 2520** Prediction of pathological complete response and prognosis in locally advanced rectal cancer

Xu YJ, Tao D, Qin SB, Xu XY, Yang KW, Xing ZX, Zhou JY, Jiao Y, Wang LL

Observational Study

- 2531 Extrahepatic cholestasis associated with paracoccidioidomycosis: Challenges in the differential diagnosis of biliopancreatic neoplasia
dos Santos JS, de Moura Arrais V, Rosseto Ferreira WJ, Ribeiro Correa Filho R, Brunaldi MO, Kemp R, Sankanrakutty AK, Elias Junior J, Bellissimo-Rodrigues F, Martinez R, Zangiacomi Martinez E, Ardengh JC

Clinical and Translational Research

- 2541 Development of a novel staging classification for Siewert II adenocarcinoma of the esophagogastric junction after neoadjuvant chemotherapy
Zhang J, Liu H, Yu H, Xu WX
- 2555 N6-methyladenosine methylation regulates the tumor microenvironment of Epstein-Barr virus-associated gastric cancer
Zhang Y, Zhou F, Zhang MY, Feng LN, Guan JL, Dong RN, Huang YJ, Xia SH, Liao JZ, Zhao K
- 2571 Hepatocellular carcinoma: An analysis of the expression status of stress granules and their prognostic value
Ren QS, Sun Q, Cheng SQ, Du LM, Guo PX
- 2592 Comprehensive analysis of clinical and biological value of *ING* family genes in liver cancer
Liu SC
- 2610 Epidemiology and prognostic nomogram for locally advanced gastric signet ring cell carcinoma: A population-based study
Yu ZH, Zhang LM, Dai ZQ, Zhang MN, Zheng SM
- 2631 Socioeconomic traits and the risk of Barrett's esophagus and gastroesophageal reflux disease: A Mendelian randomization study
Liu YX, Bin CL, Zhang L, Yang WT, An BP

Basic Study

- 2646 Complement factor I knockdown inhibits colon cancer development by affecting Wnt/ β -catenin/c-Myc signaling pathway and glycolysis
Du YJ, Jiang Y, Hou YM, Shi YB
- 2663 Fine-needle aspiration technique under endoscopic ultrasound guidance: A technical approach for RNA profiling of pancreatic neoplasms
Seyfedinova SS, Freylikhman OA, Sokolnikova PS, Samochernykh KA, Kostareva AA, Kalinina OV, Solonitsyn EG
- 2673 Comprehensive analysis of gene mutations and mismatch repair in Chinese colorectal cancer patients
Chen H, Jiang RY, Hua Z, Wang XW, Shi XL, Wang Y, Feng QQ, Luo J, Ning W, Shi YF, Zhang DK, Wang B, Jie JZ, Zhong DR
- 2683 Action of circulating and infiltrating B cells in the immune microenvironment of colorectal cancer by single-cell sequencing analysis
Zhang JP, Yan BZ, Liu J, Wang W

- 2697** Bidirectional effects of the tryptophan metabolite indole-3-acetaldehyde on colorectal cancer
Dai Z, Deng KL, Wang XM, Yang DX, Tang CL, Zhou YP
- 2716** Sm-like 5 knockdown inhibits proliferation and promotes apoptosis of colon cancer cells by upregulating p53, CDKN1A and TNFRSF10B
Mo CJ, Deng XY, Ma RL, Zhu K, Shi L, Li K
- 2727** Shi-pi-xiao-ji formula suppresses hepatocellular carcinoma by reducing cellular stiffness through upregulation of acetyl-coA acetyltransferase 1
Jian HY, Liang ZC, Wen H, Zhang Z, Zeng PH
- 2742** Aspirin suppresses hepatocellular carcinoma progression by inhibiting platelet activity
Zhao LJ, Wang ZY, Liu WT, Yu LL, Qi HN, Ren J, Zhang CG
- 2757** Circ_0004592: An auxiliary diagnostic biomarker for gastric cancer
Kong S, Xu YH, Zheng M, Ju SQ, Shi HC
- 2769** N-glycosylation of Wnt3 regulates the progression of hepatocellular carcinoma by affecting Wnt/ β -catenin signal pathway
Zhang XZ, Mo XC, Wang ZT, Sun R, Sun DQ

SYSTEMATIC REVIEWS

- 2781** Ferroptosis regulating lipid peroxidation metabolism in the occurrence and development of gastric cancer
Wang LM, Zhang WW, Qiu YY, Wang F

META-ANALYSIS

- 2793** Meta-analysis of transarterial chemoembolization combined with cryoablation *vs* transarterial chemoembolization alone for ≥ 5 cm hepatocellular carcinoma
Cheng JF, Sun QL, Tang L, Xu XJ, Huang XZ
- 2804** Dynamic contrast enhanced ultrasound in differential diagnosis of hepatocellular carcinoma: A systematic review and meta-analysis
Esposto G, Santini P, Termite F, Galasso L, Mignini I, Ainora ME, Gasbarrini A, Zocco MA
- 2816** Correlation analysis of interstitial maturity and prognosis of colorectal cancer: Meta-analysis
Liu ZJ, Zhang XW, Liu QQ, Wang SZ

SCIENTOMETRICS

- 2826** Visualization analysis of research hotspots and trends on gastrointestinal tumor organoids
Wang G, Liu T, He WT
- 2842** Trends and hotspots in gastrointestinal neoplasms risk assessment: A bibliometric analysis from 1984 to 2022
Fu QQ, Ma L, Niu XM, Zhao HX, Ge XH, Jin H, Yu DH, Yang S

LETTER TO THE EDITOR

- 2862** New perspectives in prognostication of hepatocellular carcinoma: The role and clinical implications of transient receptor potential family genes

Guan SH, Hu WJ, Wang XY, Gu YX, Zhou DH

RETRACTION NOTE

- 2865** Retraction note to: RNA-binding protein CPSF6 regulates IBSP to affect pyroptosis in gastric cancer

Wang XJ, Liu Y, Ke B, Zhang L, Liang H

ABOUT COVER

Editorial Board Member of *World Journal of Gastrointestinal Oncology*, Samy Azer, FACG, MD, PhD, Professor, Department of Medical Education, King Saud University College of Medicine, Riyadh 11461, Saudi Arabia. azer2000@optusnet.com.au

AIMS AND SCOPE

The primary aim of *World Journal of Gastrointestinal Oncology* (WJGO, *World J Gastrointest Oncol*) is to provide scholars and readers from various fields of gastrointestinal oncology with a platform to publish high-quality basic and clinical research articles and communicate their research findings online.

WJGO mainly publishes articles reporting research results and findings obtained in the field of gastrointestinal oncology and covering a wide range of topics including liver cell adenoma, gastric neoplasms, appendiceal neoplasms, biliary tract neoplasms, hepatocellular carcinoma, pancreatic carcinoma, cecal neoplasms, colonic neoplasms, colorectal neoplasms, duodenal neoplasms, esophageal neoplasms, gallbladder neoplasms, *etc.*

INDEXING/ABSTRACTING

The WJGO is now abstracted and indexed in PubMed, PubMed Central, Science Citation Index Expanded (SCIE, also known as SciSearch®), Journal Citation Reports/Science Edition, Scopus, Reference Citation Analysis, China Science and Technology Journal Database, and Superstar Journals Database. The 2023 edition of Journal Citation Reports® cites the 2022 impact factor (IF) for WJGO as 3.0; IF without journal self cites: 2.9; 5-year IF: 3.0; Journal Citation Indicator: 0.49; Ranking: 157 among 241 journals in oncology; Quartile category: Q3; Ranking: 58 among 93 journals in gastroenterology and hepatology; and Quartile category: Q3. The WJGO's CiteScore for 2023 is 4.2 and Scopus CiteScore rank 2023: Gastroenterology is 80/167; Oncology is 196/404.

RESPONSIBLE EDITORS FOR THIS ISSUE

Production Editor: Si Zhao; Production Department Director: Xiang Li; Cover Editor: Jia-Ru Fan.

NAME OF JOURNAL

World Journal of Gastrointestinal Oncology

ISSN

ISSN 1948-5204 (online)

LAUNCH DATE

February 15, 2009

FREQUENCY

Monthly

EDITORS-IN-CHIEF

Monjur Ahmed, Florin Burada

EDITORIAL BOARD MEMBERS

<https://www.wjgnet.com/1948-5204/editorialboard.htm>

PUBLICATION DATE

June 15, 2024

COPYRIGHT

© 2024 Baishideng Publishing Group Inc

INSTRUCTIONS TO AUTHORS

<https://www.wjgnet.com/bpg/gerinfo/204>

GUIDELINES FOR ETHICS DOCUMENTS

<https://www.wjgnet.com/bpg/GerInfo/287>

GUIDELINES FOR NON-NATIVE SPEAKERS OF ENGLISH

<https://www.wjgnet.com/bpg/gerinfo/240>

PUBLICATION ETHICS

<https://www.wjgnet.com/bpg/GerInfo/288>

PUBLICATION MISCONDUCT

<https://www.wjgnet.com/bpg/gerinfo/208>

ARTICLE PROCESSING CHARGE

<https://www.wjgnet.com/bpg/gerinfo/242>

STEPS FOR SUBMITTING MANUSCRIPTS

<https://www.wjgnet.com/bpg/GerInfo/239>

ONLINE SUBMISSION

<https://www.f6publishing.com>



Observational Study

Extrahepatic cholestasis associated with paracoccidioidomycosis: Challenges in the differential diagnosis of biliopancreatic neoplasia

José Sebastião dos Santos, Vitor de Moura Arrais, William José Rosseto Ferreira, Ricardo Ribeiro Correa Filho, Mariângela Ottoboni Brunaldi, Rafael Kemp, Ajith Kumar Sankanrakutty, Jorge Elias Junior, Fernando Bellissimo-Rodrigues, Roberto Martinez, Edson Zangiacomi Martinez, José Celso Ardengh

Specialty type: Gastroenterology and hepatology

Provenance and peer review: Invited article; Externally peer reviewed.

Peer-review model: Single blind

Peer-review report's classification

Scientific Quality: Grade B

Novelty: Grade A

Creativity or Innovation: Grade B

Scientific Significance: Grade A

P-Reviewer: Kotlyarov S, Russia

Received: January 15, 2024

Revised: March 20, 2024

Accepted: April 19, 2024

Published online: June 15, 2024



José Sebastião dos Santos, Vitor de Moura Arrais, William José Rosseto Ferreira, Ricardo Ribeiro Correa Filho, Rafael Kemp, Ajith Kumar Sankanrakutty, Faculdade de Medicina de Ribeirão Preto da Universidade de São Paulo (FMRP-USP), Departamento de Cirurgia e Anatomia, Ribeirão Preto 14049-900, São Paulo, Brazil

Mariângela Ottoboni Brunaldi, Universidade de São Paulo, Faculdade de Medicina de Ribeirão Preto da Universidade de São Paulo (FMRP-USP), Departamento de Patologia, Ribeirão Preto 14048900, São Paulo, Brazil

Jorge Elias Junior, Universidade de São Paulo, Faculdade de Medicina de Ribeirão Preto da Universidade de São Paulo (FMRP-USP), Departamento de Imagens Médicas, Hematologia e Oncologia Clínica, Ribeirão Preto 14048900, São Paulo, Brazil

Fernando Bellissimo-Rodrigues, Edson Zangiacomi Martinez, Universidade de São Paulo, Faculdade de Medicina de Ribeirão Preto da Universidade de São Paulo (FMRP-USP), Departamento de Medicina Social, Ribeirão Preto 14015-010, São Paulo, Brazil

Roberto Martinez, Universidade de São Paulo, Faculdade de Medicina de Ribeirão Preto da Universidade de São Paulo (FMRP-USP), Departamento de Clínica Médica, Ribeirão Preto 14015-010, São Paulo, Brazil

José Celso Ardengh, Universidade de São Paulo, Faculdade de Medicina de Ribeirão Preto da Universidade de São Paulo (FMRP-USP), Departamento de Cirurgia e Anatomia, Ribeirão Preto 14049-900, São Paulo, Brazil and Hospital Moriah, Serviço de Endoscopia Digestiva, São Paulo 04084-002, São Paulo, Brazil

Corresponding author: José Celso Ardengh, MD, MSc, PhD and FASGE Universidade de São Paulo, Faculdade de Medicina de Ribeirão Preto da Universidade de São Paulo (FMRP-USP), Departamento de Cirurgia e Anatomia, Ribeirão Preto 14049-900, São Paulo, Brazil and Hospital Moriah, Serviço de Endoscopia Digestiva, São Paulo 04084-002, São Paulo, Brazil. jcelso@uol.com.br

Abstract

BACKGROUND

Paracoccidioidomycosis (PCM) may involve the hepatic pedicle and peripan-

creatic lymph nodes, cause damage to the bile duct and manifest, exceptionally, in combination with extrahepatic cholestasis (EHC), making investigation and treatment challenging.

AIM

To investigate the management of patients with visceral PCM admitted with EHC.

METHODS

All patients diagnosed with PCM treated in a public, tertiary teaching hospital between 1982 and 2020 were retrospectively evaluated. Those also identified with EHC were allocated to two groups according to the treatment approach for the purpose of comparing clinical, laboratory, and imaging findings, resources used for etiological diagnosis, treatment results, and prognosis. Statistical analyses were performed using the linear mixed-effects model (random and fixed effects), which was adjusted using the PROC MIXED procedure of the SAS® 9.0 software, and Fisher's exact test.

RESULTS

Of 1645 patients diagnosed with PCM, 40 (2.4%) had EHC. Of these, 20 (50.0%) lived in the rural area and 29 (72.5%) were men, with a mean age of 27.1 years (3-65 years). Jaundice as first symptom and weight loss of at least 10 kg were observed in 16 patients (40.0%), and a mass in the head of the pancreas was observed in 8 (20.0%). The etiological diagnosis was made by tissue collection during surgery in 4 cases (10.0%) and by endoscopic methods in 3 cases (7.5%). Twenty-seven patients (67.5%) received drug treatment alone (Group 1), whereas 13 (32.5%) underwent endoscopic and/or surgical procedures in combination with drug treatment (Group 2). EHC was significantly reduced in both groups (40.7% in Group 1, with a mean time of 3 months; and 38.4% in Group 2, with a mean time of 7.5 months), with no statistically significant difference between them. EHC recurrence rates, associated mainly with treatment nonadherence, were similar in both groups: 37% in Group 1 and 15.4% in Group 2. The mortality rate was 18.5% in Group 1 and 23% in Group 2, with survival estimates of 71.3% and 72.5%, respectively, with no statistically significant difference.

CONCLUSION

Although PCM-related EHC is rare, it needs to be included in the differential diagnosis of malignancies, as timely treatment can prevent hepatic and extrahepatic sequelae.

Key Words: Cholestasis; Jaundice; Obstructive; Blastomycosis; Paracoccidioides; Diagnosis; Treatment

©The Author(s) 2024. Published by Baishideng Publishing Group Inc. All rights reserved.

Core Tip: Paracoccidioidomycosis (PCM) associated with extrahepatic cholestasis (EHC) is a rare condition that can mimic malignant tumors. Correct diagnosis and treatment are essential to prevent unnecessary operations. Immunoelectrophoresis has proven to be a sensitive and reliable method for diagnosis and has influenced treatment decisions. We compared the results of two groups based on the treatment and/or diagnostic approach. Of 1645 patients diagnosed with PCM, 40 (2.4%) had EHC. This study is a unique contribution to the medical literature, with the largest sample size ever reported, by drawing attention to the diagnosis of PCM in patients with EHC, especially in endemic regions.

Citation: dos Santos JS, de Moura Arrais V, Rosseto Ferreira WJ, Ribeiro Correa Filho R, Brunaldi MO, Kemp R, Sankanrakutty AK, Elias Junior J, Bellissimo-Rodrigues F, Martinez R, Zangiacomi Martinez E, Ardengh JC. Extrahepatic cholestasis associated with paracoccidioidomycosis: Challenges in the differential diagnosis of biliopancreatic neoplasia. *World J Gastrointest Oncol* 2024; 16(6): 2531-2540

URL: <https://www.wjgnet.com/1948-5204/full/v16/i6/2531.htm>

DOI: <https://dx.doi.org/10.4251/wjgo.v16.i6.2531>

INTRODUCTION

Paracoccidioidomycosis (PCM) is a systemic fungal infection caused by inhalation or ingestion of *Paracoccidioides brasiliensis*. The fungus enters the damaged respiratory, oral, or anal mucosa, predominantly affecting healthy adult men from rural areas. The location and type of injury vary with age. In older patients, there is a predominance of mucocutaneous and pulmonary lesions[1,2], whereas young people typically suffer from disseminated infection, with lymph node enlargement involving the digestive system and the abdominal lymphatic system[3,4].

The acute form of the disease affects the abdominal organs, and lesions often develop in the intestines and intra-abdominal lymph nodes[5]. Rarely, patients under 30 years of age present with severe infection characterized by diffuse reticuloendothelial system involvement[6], which may mimic systemic lymphoproliferative disorders[7]. Extrahepatic cholestasis (EHC) occurs in 2.2% to 6.6% of patients with PCM[8,9] and is often related to bile duct obstruction by lymph

nodes in the hepatic pedicle and close to the head of the pancreas, wall injury, or, more rarely, hepatitis secondary to PCM[4,8].

In PCM-related EHC, the clinical presentation and biochemical and imaging findings may simulate epithelial and lymphatic neoplasms that affect the biliary and pancreatic ducts, making the process of differential diagnosis challenging [10,11]. In some cases, when the epidemiological and clinical aspects of PCM are not properly considered, the patient undergoes invasive tests, and the diagnosis is made by laparotomy and lymph node biopsy[11-13].

This study aims to highlight aspects of the approach and prognosis of PCM-related EHC, with the goal of guiding physicians and health care systems regarding the differential diagnosis of patients with EHC and wasting syndrome in endemic regions, as well as the adoption of strategies to ensure access and adherence to timely treatment.

MATERIALS AND METHODS

Patient selection

The medical records of patients diagnosed with PCM treated from 1982 to 2020 at Hospital das Clínicas of Faculdade de Medicina de Ribeirão Preto at University of São Paulo (HCFMRP-USP) were evaluated. HCFMRP-USP is a public, tertiary teaching hospital of reference in the Brazilian Unified Health System. Included patients were diagnosed with PCM based on serological tests and isolation of the fungus from lymph nodes, mucous membranes, skin, expansile lesions in the abdomen, and secretions from fistulized lymph nodes. EHC was confirmed by biochemical and imaging tests.

Diagnosis and treatment of PCM

For the purpose of comparing the approach, results, and prognosis, patients were allocated to two groups according to whether they received drug treatment alone or drug treatment in combination with endoscopic/surgical procedures for the diagnosis and treatment of EHC.

Group 1 (G1): Patients receiving drug treatment, which consisted of intravenous administration of amphotericin B, combined with oral sulfonamide or imidazole compounds, for a prolonged period if on an inpatient basis or for maintenance if on an outpatient basis.

Group 2 (G2): Patients undergoing surgical and/or endoscopic procedures for the diagnosis and treatment of EHC. The procedures included cholecystectomy with radiological investigation of the bile ducts, biopsy of hilar or peripancreatic lymph nodes, biliodigestive anastomosis, and endoscopic procedures such as endoscopic retrograde cholangiopancreatography (ERCP) with placement of a stent in the bile duct for drainage (Figure 1), endoscopic ultrasound (US)-guided fine-needle aspiration (EUS-FNA) for the diagnosis of abdominal masses, and biliary cholangioscopy for biopsy of the common bile duct wall (Figures 2 and 3).

Statistical analysis and ethics approval

The number of patients with PCM identified during the study period determined the sample size. Statistical analyses were performed using the linear mixed-effects model (random and fixed effects), which was adjusted using the PROC MIXED procedure of the SAS® 9.0 software. Fisher's exact test was used to evaluate the variables found in the imaging tests and EHC recurrence between groups.

The study was approved by the Research Ethics Committee of HCFMRP-USP under number 4580249 on March 09, 2021.

RESULTS

Patients and symptoms

Among 1645 patients diagnosed with PCM during the study period, 40 (2.4%) had EHC. Of these, 20 (50.0%) lived in the rural area and 29 (72.5%) were men, with a mean age of 27.1 years (3 to 65 years).

Jaundice was the first symptom in 16 patients (40.0%). In the remaining patients, the mean time until EHC development was 34.3 months (1 month to 6.1 years). Daily fever was observed in 60.0% of patients, and weight loss of at least 10 kg was observed in 40%. Lymph node enlargement was observed in 85.0% of cases, hepatomegaly in 70.0%, and splenomegaly in 62.5%. Pruritus was the only symptom more commonly found in G2 ($P = 0.03$) (Table 1).

Twenty-seven patients received drug treatment alone (67.5%; G1), while 13 (32.5%) underwent endoscopic treatment and/or surgery in addition to drug treatment (G2).

Laboratory tests and counterimmunoelectrophoresis

Total and direct bilirubin, alkaline phosphatase, and alanine aminotransferase levels were elevated in both groups, with no statistically significant difference between them. After treatment, there was a significant reduction in EHC markers, but also without statistically significant difference between the two groups. Hypoalbuminemia was observed in both groups. After treatment, a more pronounced improvement was observed in G1, but without statistically significant differences in the pre- and post-treatment comparison (Table 2).

Counterimmunoelectrophoresis (CIE) was performed in all patients for the diagnosis of PCM and/or to evaluate treatment effect. Before treatment, CIE values were significantly elevated in G1. After treatment, there was a significant reduction in CIE in both groups, with no statistically significant difference between them (Figure 4).

Table 1 Clinical manifestations of patients with paracoccidioidomycosis and extrahepatic cholestasis allocated to the clinical management (group 1) and clinical/endoscopic/surgical management (group 2) groups, *n* (%)

Symptom	Group 1 (<i>n</i> = 27)	Group 2 (<i>n</i> = 13)	<i>P</i> value
Abdominal pain	26 (96.2)	10 (76.9)	0.092
Lymphadenomegaly	25 (92.5)	9 (69.2)	0.074
Hepatomegaly	21 (77.7)	7 (53.8)	0.153
Skin lesions	21 (77.7)	12 (92.3)	0.393
Choluria	18 (66.6)	7 (53.8)	0.498
Splenomegaly	18 (66.6)	7 (53.8)	0.498
Fever	17 (62.9)	7 (53.8)	0.733
Vomiting	12 (44.4)	5 (38.5)	1.000
Weight loss (> 10 kg)	8 (29.6)	8 (61.5)	0.085
Ascites	7 (25.9)	3 (23.0)	1.000
Pruritus	6 (22.2)	8 (61.5)	0.031

Table 2 Mean level of total bilirubin, direct bilirubin, alkaline phosphatase, aspartate aminotransferase, and albumin before and after treatment of patients with paracoccidioidomycosis and extrahepatic cholestasis allocated to groups 1 and 2

Laboratory	Pre-group 1	Post-group 1	Pre-group 2	Post-group 2
TB (mg/dL)	5.10	1.90 ^a	6.60	0.90 ^a
DB (mg/dL)	3.20	0.40 ^a	4.40	0.28 ^a
AP (U/L)	1144.40	255.40 ^a	1045.00	192.70 ^a
AST (U/L)	94.10	55.90 ^a	99.60	45.60 ^a
Albumin (mg/dL)	2.80	4.10	3.10	3.50

^a*P* > 0.05.

TB: Total bilirubin; DB: Direct bilirubin; AP: Alkaline phosphatase; AST: Aspartate aminotransferase.

Imaging findings

US and computed tomography (CT) revealed dilation of the bile ducts, hepatomegaly, splenomegaly, and hilar or retroperitoneal lymph node enlargement (Table 3). Nine patients (32%) underwent ERCP: 1 procedure failed, 1 revealed normal bile ducts, and 7 revealed diffuse involvement of the bile duct wall, dilation of the bile ducts, and alternating segments of biliary narrowing and dilation. These changes may resemble those seen in primary sclerosing cholangitis (Figure 1D and E).

G1: Follow-up and evolution

Clinical treatment, consisting of intravenous amphotericin B or trimethoprim-sulfamethoxazole combined with oral sulfonamide or imidazole compounds for a prolonged period, was the initial option in 27 patients (67.6%) diagnosed with PCM. EHC resolution occurred in 13 patients (48.1%), with a mean time of 3 months. Two patients (7.4%) required second-line drug treatment: The first due to a significant increase in canalicular enzymes after receiving trimethoprim-sulfamethoxazole, and the second due to therapeutic failure of the initial drug. Five patients (18.5%) experienced partial EHC improvement but were lost to follow-up before achieving complete resolution. Two patients (7.4%) experienced recurrence after the completion of clinical treatment: One patient was subsequently diagnosed with phagocytic immunodeficiency and hypogammaglobulinemia and was referred to the immunology department, and the other patient was lost to follow-up during the second therapeutic regimen.

There were 5 deaths in this group (18.5%), 2 children, and 3 adults. Four occurred in the first decade of follow-up and 1 in the second decade. One child had malnutrition and ascites and the other had multiple hepatic granulomas on autopsy. One of the adults was already in poor general condition, another died due to complications of chronic pancreatitis, and the medical records of the third adult were incomplete.

G2: Follow-up and evolution

Diagnosis and/or treatment was performed using an endoscopic/surgical approach in 13 patients (32.0%). ERCP was indicated in 9 patients (69.0%), 4 of whom (44.4%) underwent biliary drainage with a plastic stent. Surgical treatment was

Table 3 Incidence of abnormal imaging findings in patients with paracoccidioidomycosis and extrahepatic cholestasis allocated to groups 1 and 2, *n* (%)

Imaging finding	Group 1	Group 2	<i>P</i> value
	<i>n</i> = 27	<i>n</i> = 13	
Abdominal lymphadenomegaly	21 (77.7)	10 (76.9)	1.000
Hepatomegaly	20 (74.0)	7 (53.8)	0.283
Biliary dilatation	18 (66.6)	10 (76.9)	0.715
Splenomegaly	4 (14.8)	6 (46.1)	0.052
Pancreatic head mass	3 (11.0)	5 (38.0)	1.000

performed in 8 patients and, in addition to lymph node and/or liver biopsies, 2 patients underwent cholecystectomy and 3 underwent cholecystectomy plus biliodigestive anastomosis (hepaticojejunostomy in 2 and hepaticogastrostomy in 1).

The final diagnosis of PCM-related EHC was obtained by histopathological evaluation of lymph nodes, removed during surgery, in 4 patients (31.0%). In 2 patients, the diagnosis was made by EUS-FNA, while in 1 patient, it was made by ERCP followed by cholangioscopy and biopsy (Figures 2 and 3).

EHC resolution occurred in 7 patients (53.8%), with a mean time of 7.5 months. EHC did resolve after endoscopic biliary drainage in 2 patients (15.4%): One was diagnosed with Hodgkin's lymphoma during hospitalization, and the other continued to exhibit signs of EHC at lost to follow-up. The remaining patient (7.7%) showed signs of cholestasis 9 years after hepaticojejunostomy, but there was no record of EHC etiology.

Three patients died in this group (23.0%), all during the first decade of follow-up. These included 3 adults: 1 following ventriculoperitoneal shunting to treat PCM-related meningitis and 2 resulting from postoperative cardiorespiratory complications (one after open cholecystectomy, and the other after hepaticogastrostomy).

Recurrence and treatment adherence

Recurrence of EHC was observed in both groups, with no statistically significant difference between them. The main cause was nonadherence to treatment: 10 patients (37.0%) in G1 *vs* 2 patients (15.4%) in G2; *P* = 0.271).

Survival estimates

During the follow-up period, 8 patients with PCM and EHC died, generating an overall mortality rate of 20.0%, with an estimated survival rate of approximately 71.2% in 38 years. The mortality rate was 18.5% in G1 and 23% in G2, with survival estimates of 71.3% and 72.5%, respectively, with no statistically significant difference (*P* > 0.05) between the groups (Figure 5).

In G1, two children: One with malnutrition and ascites, and the other with several hepatic granulomas observed on autopsy; and an adult already admitted in poor general condition: Died within 12 d of admission. Another patient died from complications of chronic pancreatitis, and one patient lacked accurate information in the medical records.

In G2, 1 patient died after ventriculoperitoneal shunting to treat meningitis caused by PCM and 2 died from postoperative cardiorespiratory complications (1 from hepaticogastrostomy, and the other from open cholecystectomy).

Therefore, in G1, 4 patients died during the first decade of follow-up and 1 patient died during the second decade. In G2, 3 patients died during the first decade of follow-up.

DISCUSSION

Among community-acquired systemic mycoses, PCM is the most relevant in South America[1,2,6]. The first case presenting with an abdominal tumor mimicking a malignant neoplasm was described in 1903[14]. Since then, sporadic reports have been published, highlighting the importance of including PCM in the differential diagnosis of abdominal masses in young men from rural areas and endemic regions[5,14].

On the other hand, there are few reports of biliary and peripancreatic involvement in PCM and the circumstances that lead some patients with EHC and consumptive syndrome to being initially treated based on a diagnosis of epithelial or lymphoid neoplasm[12,13,15]. Thus, the unprecedented characterization of a series of cases through critical analysis of the diagnostic and therapeutic approaches is justified, with emphasis on the incorporation of minimally invasive methods, such as puncture with EUS-guided biopsy of the lymph nodes and cholangioscopy with biopsy, as well as the adoption of measures that ensure adherence to treatment.

The number of patients with PCM who also presented EHC in this study was low (approximately 2.4%), but within the rates already reported in the scarce literature on the topic[13,16]. Young men (< 30 years of age) from rural areas, exposed to the environment, were the most affected. In young adults, the disease usually presents in the acute or subacute form and rapidly progresses, with lymphatic and hematogenous involvement associated with depressed cellular immunity and maintenance of the humoral immune response[7,8].

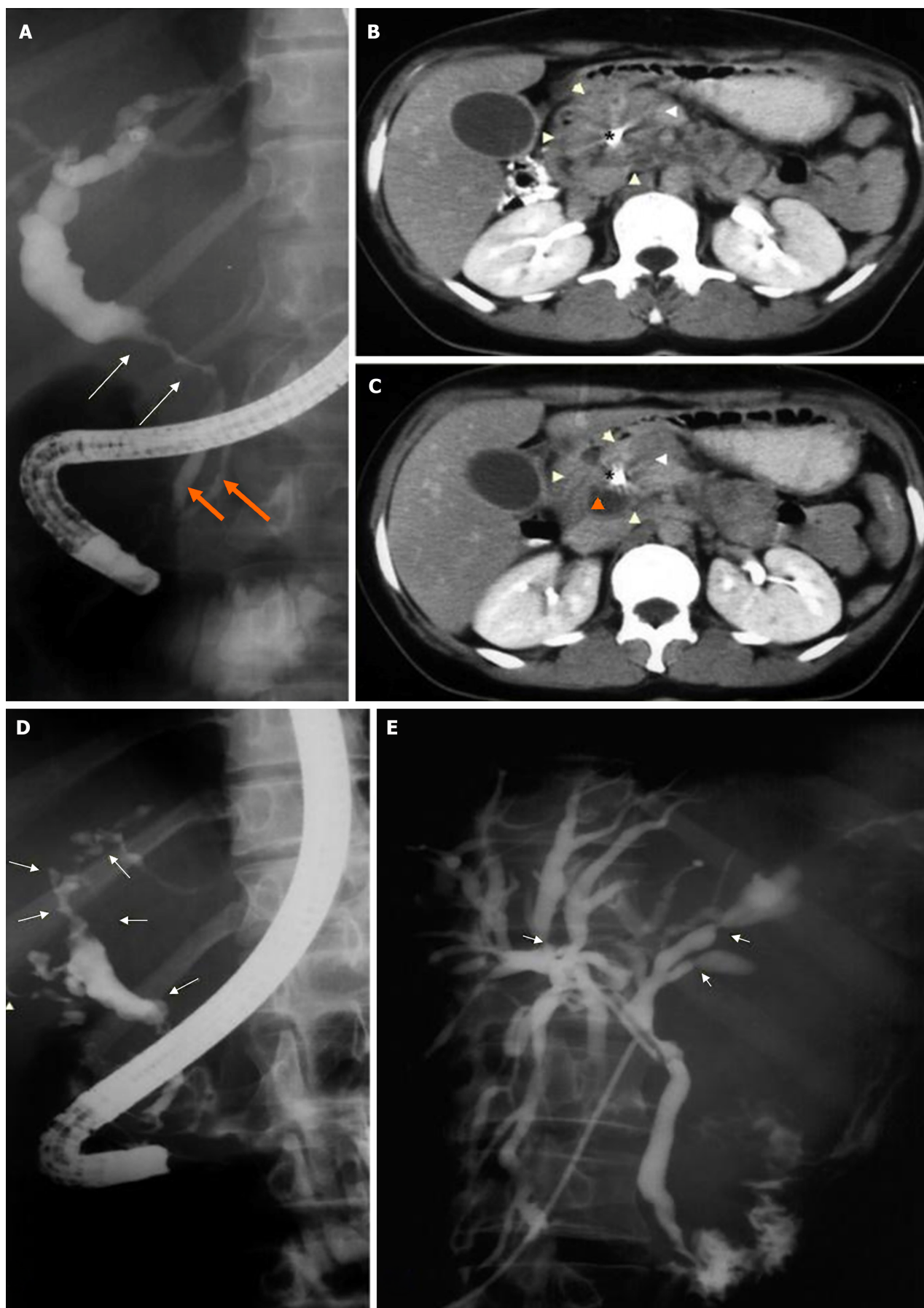

Figure 1 Paracoccidioidomycosis-related extrahepatic cholestasis mimicking cholangiocarcinoma and primary sclerosing cholangitis. A: Endoscopic retrograde cholangiopancreatography showing abrupt stenosis of the common bile duct and irregular walls (white arrows). The intrahepatic bile duct is

dilated, while the distal common bile duct and pancreatic duct have normal calibers (orange arrows); B and C: Computed tomography after placement of a plastic stent in the bile duct (asterisk*) showing enlargement of the pancreas head (white arrowheads) and a cystic component (orange arrow); D: Endoscopic retrograde cholangiopancreatography before treatment showing irregularities in the wall of the intra and extrahepatic bile ducts, with areas of segmental stenosis and dilation (white arrows), similar to primary sclerosing cholangitis; E: T-tube cholangiography 1 month after drug treatment showing improvement of wall irregularities and areas of stenosis. There is slight residual dilation and restricted areas of stenosis (white arrows).

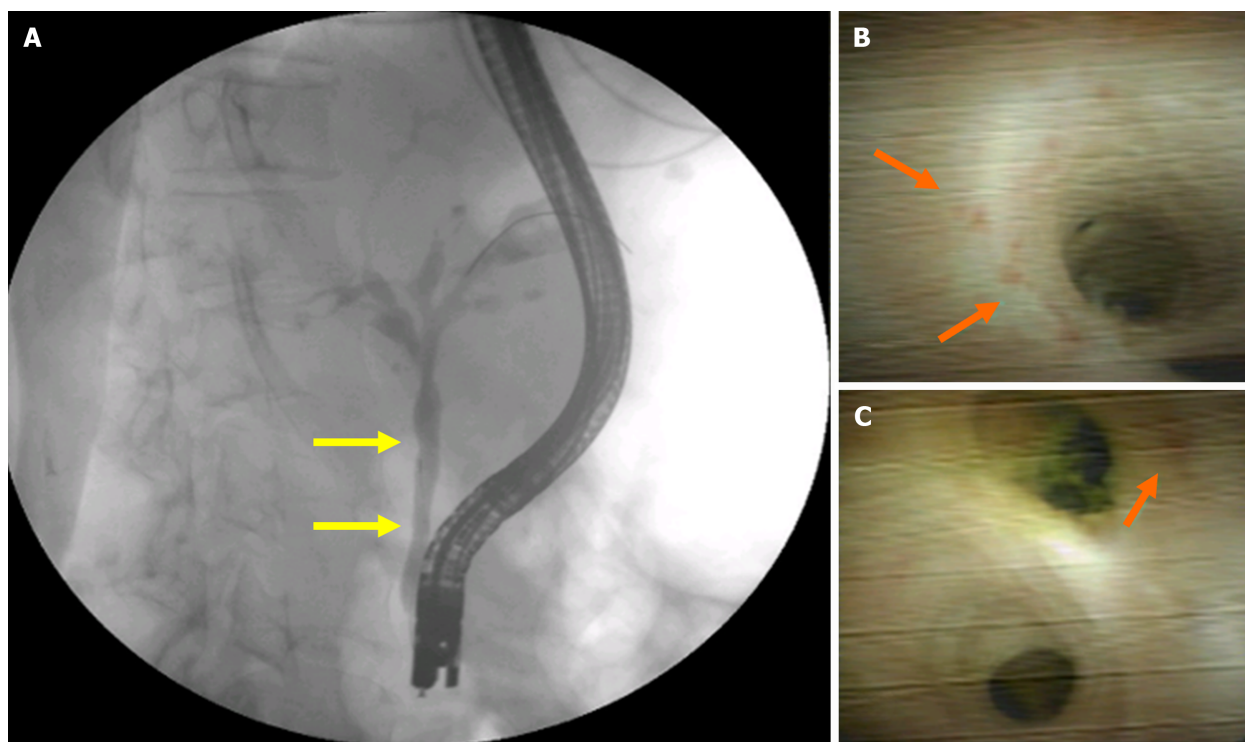

Figure 2 Cholestasis, consumptive syndrome, and jaundice associated with blastomycosis. A: Endoscopic retrograde cholangiopancreatography revealing irregularities in the wall of the common distal bile duct (yellow arrows); B and C: Images obtained by cholangioscopy biopsy of the distal common bile duct wall, which shows some superficial irregularity (orange arrows).

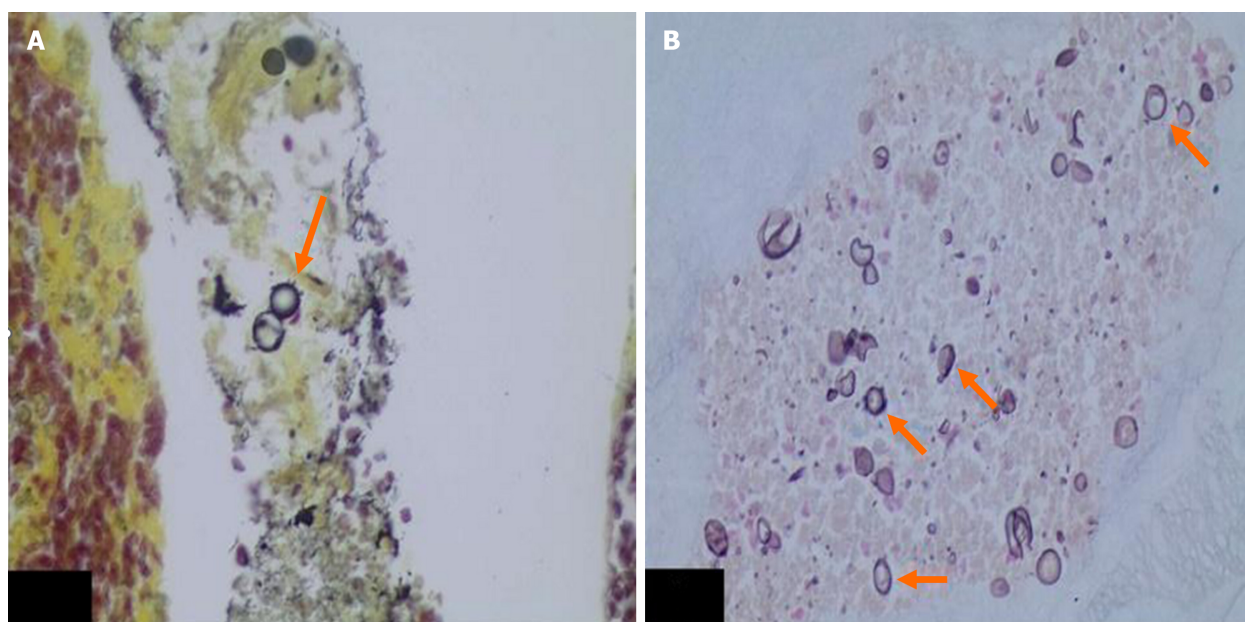

Figure 3 Cholangioscopy biopsy. A and B: Presence of rounded fungal structures, detected by the Gomori's methenamine silver (GMS) staining method, with multiple sporulation (orange arrows) compatible with paracoccidioidomycosis (GMS, 400 ×).

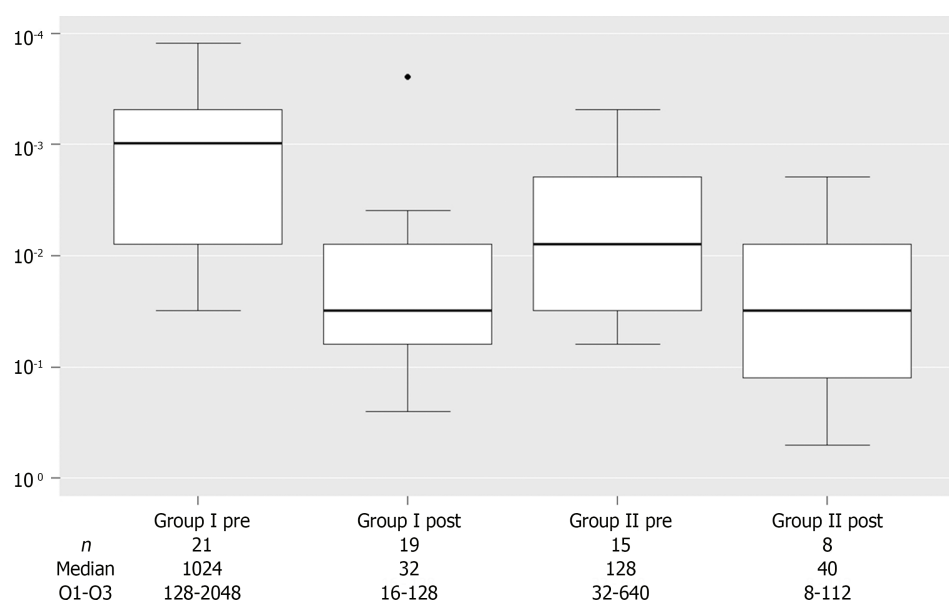

Figure 4 Pre- and post-treatment counterimmunoelectrophoresis values in patients with paracoccidioidomycosis and extrahepatic cholestasis allocated to groups 1 and 2.

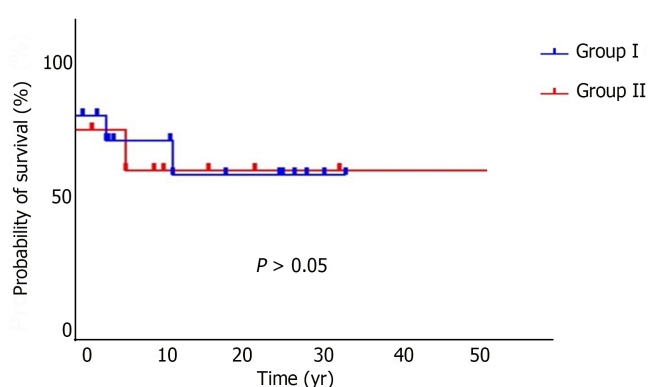

Figure 5 Survival estimates by group.

In patients with PCM-related EHC, the jaundice was the first sign in 40% of cases; in the remaining patients, it developed after a mean of 34.3 months (1.0 m to 6.1 y). The association between EHC and consumptive syndrome, which also occurs in 40% of cases, may simulate proliferative diseases, as most patients are young, or periampullary or bile duct neoplasms, as approximately 20% of patients have a mass in the head of the pancreas and 70% have stenosis with biliary duct dilation. This clinical presentation, associated with abnormal laboratory and imaging tests, should guide the investigation and performance of adequate tests.

In the first phase, patients in G2 who had EHC, pruritus more frequently than G1 patients, and consumptive syndrome without typical lesions in other organs underwent conventional surgery. However, with the advent of EUS and cholangioscopy in the last 20 years, an etiological diagnosis can be obtained, and biliary drainage can be performed using endoscopy combined with drug treatment. A minimally invasive approach can potentially reduce mortality, since 3 of the 4 deaths in G2 resulted from complications of conventional surgical procedures.

No statistically significant differences were observed in terms of disease severity, initial symptoms, or serum levels of alkaline phosphatase, gamma-glutamyltransferase, bilirubin, aminotransferases, and albumin between the two groups. Radiological findings compatible with EHC also did not differ between the groups. CIE values were higher in G1 ($P < 0.05$), which may explain the diagnosis and treatment outcomes in this group. Therefore, with the exception of patients with suspected malignant pancreatic and biliary lesions and intense pruritus, among the parameters analyzed, no other clinical and laboratory factor supported the performance of endoscopic or surgical procedures.

EHC resolution was similar between the two groups, and jaundice did not resolve in only 2 patients (7.4%) after drug treatment. The mortality rate was 18.5% in G1 and 23% in G2, the latter being clearly associated with postoperative complications despite the severity of patients' conditions. After excluding patients who did not adhere to treatment, there was no statistically significant difference in EHC recurrence between the two groups. After treatment, there was a trend toward normalization of serum levels of alkaline phosphatase, gamma-glutamyltransferase, bilirubin, aminotransferases, and albumin and CIE values, with no statistically significant difference between the groups.

Among the 13 patients who underwent surgical treatment, 4 (30.8%) were suspected of having a malignant neoplasm of the head of the pancreas or the extrahepatic bile duct. The presence of marked EHC, without pain, accompanied by weight loss and intense pruritus is suggestive of epithelial neoplasm of the pancreatobiliary tract, in the same way that peripheral and abdominal lymph node involvement, associated with hepatosplenomegaly, is suggestive of lymphoproliferative disorders. In these patients, with relevant epidemiological data, it is extremely important to perform CIE and investigate the presence of fungi in the affected structures.

EHC was successfully resolved with clinical treatment in most patients. In those who used medications regularly, jaundice regressed in approximately 3 months, which is not enough time for EHC to cause irreversible hepatic damage. Therefore, the treatment of PCM-related EHC should always be drug-based, given its acceptable results and the number of complications arising from surgical therapy.

This study has some limitations, including its retrospective nature, extended study period (38 years), single-center design, and the fact that diagnostic and therapeutic strategies for patients with PCM-related EHC in the 1980s and 1990s were different from those used today. However, these limitations do not affect the conclusions, since this disease is rare, with an incidence of 2.4%. Furthermore, there is no case series in the literature describing a larger number of patients.

The results of this study allow us to infer that PCM-related EHC is rare, that it may occur in the acute or subacute form (juvenile type), and that it may present as disseminated/severe infection in some cases. It affects young men from rural areas, who present with weight loss, fever, and superficial and abdominal adenomegaly occurring in association with or preceding jaundice.

Drug treatment with oral or intravenous antifungals is effective, and adherence to clinical treatment promotes rapid clinical and laboratory recovery from EHC in most patients before irreversible liver damage occurs. Surgical treatment is reserved for patients for whom clinical treatment is ineffective, which is exceptional, or when PCM is suspected based on epidemiology and cannot be confirmed using conventional methods.

CONCLUSION

In conclusion, young patients with EHC from rural areas, especially males, who present with painless jaundice and weight loss and in whom physical and imaging examinations reveal obstructive changes in the pancreatobiliary tract should be specifically evaluated for PCM, initially with laboratory tests and, if necessary, with the use of minimally invasive methods to diagnose and, eventually, drain the bile duct. Additionally, methods for monitoring PCM-related EHC, especially over 15 years, can reduce mortality.

FOOTNOTES

Author contributions: dos Santos JS and Ardengh JC were the guarantors and designed the study, drafted the initial manuscript, and revised the article critically for important intellectual content; de Moura Arrais V, Rosseto Ferreira WJ, and Ribeiro Correa Filho R participated in the acquisition, analysis, and interpretation of data; Brunaldi MO participated in the interpretation of data; Kemp R, Sankanrakutty AK, Elias Junior J, Bellissimo-Rodrigues F, Martinez R, and Zangiacomi Martinez E participated in the acquisition and analysis of data.

Institutional review board statement: The study was reviewed and approved by the Research Ethics Committee of HCFMRP-USP (Approval No. 4580249).

Informed consent statement: The informed consent was waived from the patients as the study is retrospective, poses no risk to the patient's health, and does not involve intervention or contact with them. Patient data will be anonymously compiled in a table with a password to minimize the risk of identity exposure.

Conflict-of-interest statement: The authors report no conflicts of interest.

Data sharing statement: Data can be acquired from the corresponding author.

STROBE statement: The authors have read the STROBE Statement – checklist of items, and the manuscript was prepared and revised according to the STROBE Statement – checklist of items.

Open-Access: This article is an open-access article that was selected by an in-house editor and fully peer-reviewed by external reviewers. It is distributed in accordance with the Creative Commons Attribution NonCommercial (CC BY-NC 4.0) license, which permits others to distribute, remix, adapt, build upon this work non-commercially, and license their derivative works on different terms, provided the original work is properly cited and the use is non-commercial. See: <https://creativecommons.org/licenses/by-nc/4.0/>

Country/Territory of origin: Brazil

ORCID number: José Sebastião dos Santos 0000-0001-5118-0361; Vitor de Moura Arrais 0000-0002-4046-2862; William José Rosseto Ferreira 0009-0001-0124-1936; Ricardo Ribeiro Correa Filho 0009-0006-5337-7073; Mariângela Ottoboni Brunaldi 0000-0002-7404-6779; Rafael Kemp 0000-0001-8008-2322; Ajith Kumar Sankanrakutty 0000-0002-2689-6242; Jorge Elias Junior 0000-0002-1158-1045; Fernando Bellissimo-Rodrigues 0000-0002-3736-7127; Roberto Martinez 0000-0001-6906-7981; Edson Zangiacomi Martinez 0000-0002-0949-3222; Jose Celso Ardengh 0000-0002-

5932-2499.

S-Editor: Chen YL

L-Editor: A

P-Editor: Cai YX

REFERENCES

- 1 **Peçanha PM**, Peçanha-Pietrobon PM, Grão-Velloso TR, Rosa Júnior M, Falqueto A, Gonçalves SS. Paracoccidioidomycosis: What We Know and What Is New in Epidemiology, Diagnosis, and Treatment. *J Fungi (Basel)* 2022; **8** [PMID: 36294662 DOI: 10.3390/jof8101098]
- 2 **Hahn RC**, Hagen F, Mendes RP, Burger E, Nery AF, Siqueira NP, Guevara A, Rodrigues AM, de Camargo ZP. Paracoccidioidomycosis: Current Status and Future Trends. *Clin Microbiol Rev* 2022; **35**: e0023321 [PMID: 36074014 DOI: 10.1128/cmr.00233-21]
- 3 **Silva AR**, Vargas PA, Ribeiro AC, Martinez-Mata G, Coletta RD, Lopes MA. Fine needle aspiration cytology in the diagnosis of cervical tuberculosis and paracoccidioidomycosis. *Cytopathology* 2010; **21**: 66-68 [PMID: 19291175 DOI: 10.1111/j.1365-2303.2009.00644.x]
- 4 **Maymó Argañaraz M**, Luque AG, Tosello ME, Perez J. Paracoccidioidomycosis and larynx carcinoma. *Mycoses* 2003; **46**: 229-232 [PMID: 12801369 DOI: 10.1046/j.1439-0507.2003.00881.x]
- 5 **Prado FL**, Prado R, Gontijo CC, Freitas RM, Pereira MC, Paula IB, Pedrosa ER. Lymphoabdominal paracoccidioidomycosis simulating primary neoplasia of the biliary tract. *Mycopathologia* 2005; **160**: 25-28 [PMID: 16160765 DOI: 10.1007/s11046-005-2670-x]
- 6 **Benard G**, Neves CP, Gryscek RC, Duarte AJ. Severe juvenile type paracoccidioidomycosis in an adult. *J Med Vet Mycol* 1995; **33**: 67-71 [PMID: 7650582 DOI: 10.1080/02681219580000141]
- 7 **Franco M**, Montenegro MR, Mendes RP, Marques SA, Dillon NL, Mota NG. Paracoccidioidomycosis: a recently proposed classification of its clinical forms. *Rev Soc Bras Med Trop* 1987; **20**: 129-132 [PMID: 3507739 DOI: 10.1590/s0037-86821987000200012]
- 8 **Bernardes Filho F**, Sgarbi I, Flávia da Silva Domingos S, Sampaio RCR, Queiroz RM, Fonseca SNS, Hay RJ, Towersey L. Acute paracoccidioidomycosis with duodenal and cutaneous involvement and obstructive jaundice. *Med Mycol Case Rep* 2018; **20**: 21-25 [PMID: 30148057 DOI: 10.1016/j.mmcr.2018.01.005]
- 9 **Cazzo E**, Ferrer JA, Chaim EA. Obstructive jaundice secondary to paracoccidioidomycosis. *Trop Gastroenterol* 2015; **36**: 46-47 [PMID: 26591954 DOI: 10.7869/tg.244]
- 10 **Teixeira F**, Gayotto LC, De Brito T. Morphological patterns of the liver in South American blastomycosis. *Histopathology* 1978; **2**: 231-237 [PMID: 700600 DOI: 10.1111/j.1365-2559.1978.tb01716.x]
- 11 **Lima TB**, Domingues MA, Caramori CA, Silva GF, de Oliveira CV, Yamashiro Fda S, Franzoni Lde C, Sasaki LY, Romeiro FG. Pancreatic paracoccidioidomycosis simulating malignant neoplasia: case report. *World J Gastroenterol* 2013; **19**: 5750-5753 [PMID: 24039371 DOI: 10.3748/wjg.v19.i34.5750]
- 12 **Chaib E**, de Oliveira CM, Prado PS, Santana LL, Toloi Júnior N, de Mello JB. Obstructive jaundice caused by blastomycosis of the lymph nodes around the common bile duct. *Arg Gastroenterol* 1988; **25**: 198-202 [PMID: 3268076]
- 13 **Shikanai-Yasuda MA**, Conceição YM, Kono A, Rivitti E, Campos AF, Campos SV. Neoplasia and paracoccidioidomycosis. *Mycopathologia* 2008; **165**: 303-312 [PMID: 18780466 DOI: 10.1007/s11046-007-9047-2]
- 14 **Blanchard R**, Schwartz E, Binot J. Sur une blastomycose intra-peritonéale. *Arch Parasitol* 1903; **7**: 489
- 15 **da Cruz ER**, Forno AD, Pacheco SA, Bigarella LG, Ballotin VR, Salgado K, Freisbelen D, Michelin L, Soldera J. Intestinal Paracoccidioidomycosis: Case report and systematic review. *Braz J Infect Dis* 2021; **25**: 101605 [PMID: 34461048 DOI: 10.1016/j.bjid.2021.101605]
- 16 **Fiorillo M**, Martinez R, Moraes C. Blastomycose sul americana. In: Del Negro G, Lacaz CS, Fiorillo M. Paracoccidioidomycose. São Paulo: Sarvier, 1982: 179-193



Published by **Baishideng Publishing Group Inc**
7041 Koll Center Parkway, Suite 160, Pleasanton, CA 94566, USA

Telephone: +1-925-3991568

E-mail: office@baishideng.com

Help Desk: <https://www.f6publishing.com/helpdesk>

<https://www.wjgnet.com>

