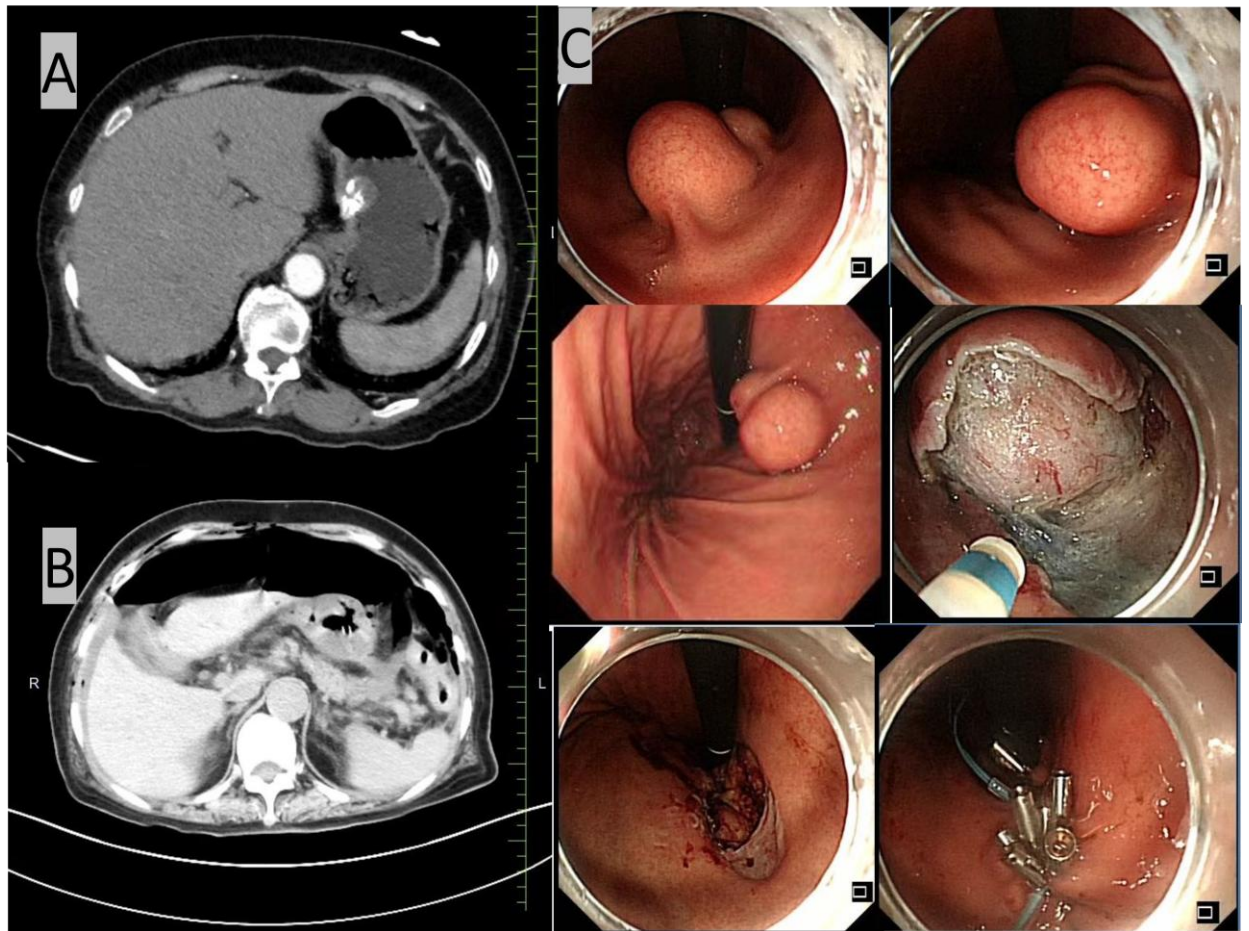




Supplementary Figure 1: Imaging and endoscopic findings of gastric gastrointestinal stromal tumors and postoperative perforation. A: Preoperative abdominal computed tomography scan of gGIST patients. B: Postoperative abdominal computed tomography scan revealing pneumoperitoneum and signs of peritoneal inflammation, indicative of postoperative perforation. C: Endoscopic images depicting the process of endoscopic resection for gGISTs.