

**Supplemental Figure 1** Use a syringe to inject high concentration of normal saline (10% NaCl) into the 3830 sheath to reduce the impedance.

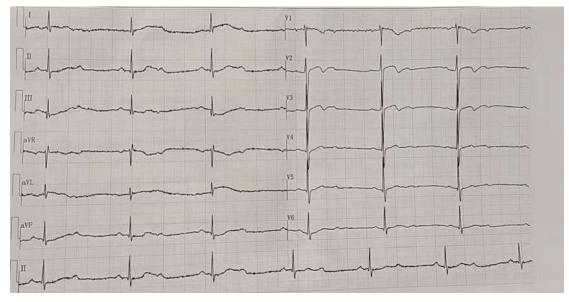

**Supplemental Figure 2** Electrocardiogram (ECG) presented 2:1 atrioventricular block (AVB).

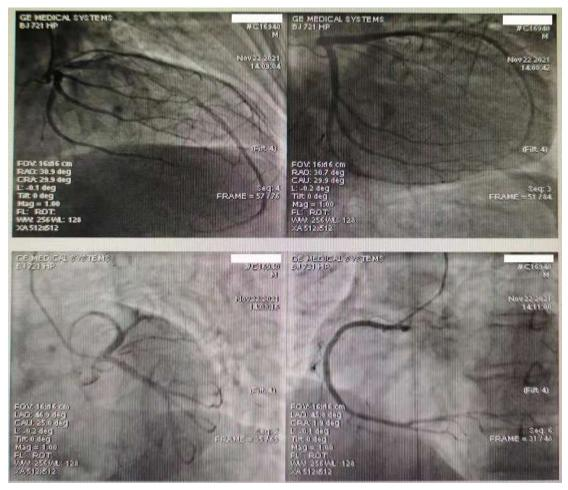

**Supplemental Figure 3** Coronary angiography (CAG) showed no significant stenosis of coronary vessels

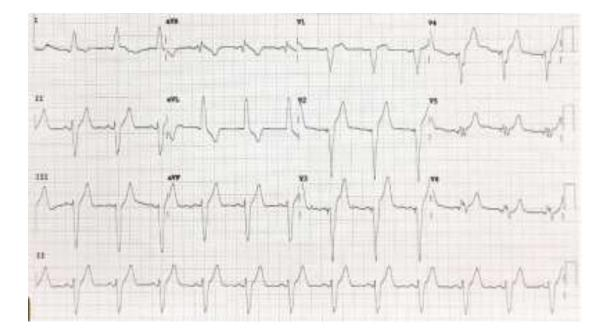

Supplemental Figure 4 Electrocardiogram (ECG) after operation of the patient.

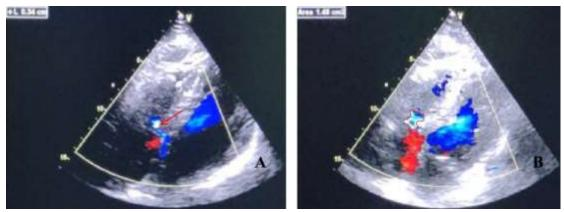

**Supplemental Figure 5** Supplemental Figure 5 Ultrasound image of the patient after LBBP implantion showed mild tricuspid regurgitation. A: The red arrow represents vena contracta width is 0.34cm; B: The red circle represents vena contracta area is 1.43cm<sup>2</sup>.