World Journal of *Clinical Cases*

World J Clin Cases 2021 June 26; 9(18): 4460-4880





Published by Baishideng Publishing Group Inc

W J C C World Journal of Clinical Cases

Contents

Thrice Monthly Volume 9 Number 18 June 26, 2021

OPINION REVIEW

4460 Surgery for pancreatic tumors in the midst of COVID-19 pandemic

> Kato H, Asano Y, Arakawa S, Ito M, Kawabe N, Shimura M, Hayashi C, Ochi T, Yasuoka H, Higashiguchi T, Kondo Y, Nagata H, Horiguchi A

REVIEW

Roles of exosomes in diagnosis and treatment of colorectal cancer 4467 Umwali Y, Yue CB, Gabriel ANA, Zhang Y, Zhang X

MINIREVIEWS

- 4480 Dynamics of host immune responses to SARS-CoV-2 Taherkhani R, Taherkhani S, Farshadpour F
- 4491 Current treatment for hepatitis C virus/human immunodeficiency virus coinfection in adults Laiwatthanapaisan R, Sirinawasatien A
- 4500 Anti-tumor effect of statin on pancreatic adenocarcinoma: From concept to precision medicine Huang CT, Liang YJ
- 4506 Roles of vitamin A in the regulation of fatty acid synthesis Yang FC, Xu F, Wang TN, Chen GX

ORIGINAL ARTICLE

Basic Study

Identification of the circRNA-miRNA-mRNA regulatory network and its prognostic effect in colorectal 4520 cancer

Yin TF, Zhao DY, Zhou YC, Wang QQ, Yao SK

4542 Tetramethylpyrazine inhibits proliferation of colon cancer cells in vitro Li H, Hou YX, Yang Y, He QQ, Gao TH, Zhao XF, Huo ZB, Chen SB, Liu DX

Case Control Study

Significance of highly phosphorylated insulin-like growth factor binding protein-1 and cervical length for 4553 prediction of preterm delivery in twin pregnancies

Lan RH, Song J, Gong HM, Yang Y, Yang H, Zheng LM



Contor	World Journal of Clinical Cases
Conten	Thrice Monthly Volume 9 Number 18 June 26, 2021
	Retrospective Cohort Study
4559	Expected outcomes and patients' selection before chemoembolization—"Six-and-Twelve or Pre-TACE-Predict" scores may help clinicians: Real-life French cohorts results
	Adhoute X, Larrey E, Anty R, Chevallier P, Penaranda G, Tran A, Bronowicki JP, Raoul JL, Castellani P, Perrier H, Bayle O, Monnet O, Pol B, Bourliere M
	Retrospective Study
4573	Application of intelligent algorithms in Down syndrome screening during second trimester pregnancy
	Zhang HG, Jiang YT, Dai SD, Li L, Hu XN, Liu RZ
4585	Evaluation of a five-gene signature associated with stromal infiltration for diffuse large B-cell lymphoma
	Nan YY, Zhang WJ, Huang DH, Li QY, Shi Y, Yang T, Liang XP, Xiao CY, Guo BL, Xiang Y
4599	Efficacy of combination of localized closure, ethacridine lactate dressing, and phototherapy in treatment of severe extravasation injuries: A case series
	Lu YX, Wu Y, Liang PF, Wu RC, Tian LY, Mo HY
4607	Observation and measurement of applied anatomical features for thoracic intervertebral foramen puncture on computed tomography images
	Wang R, Sun WW, Han Y, Fan XX, Pan XQ, Wang SC, Lu LJ
4617	Histological transformation of non-small cell lung cancer: Clinical analysis of nine cases
	Jin CB, Yang L
4627	Diagnostic value of amygdala volume on structural magnetic resonance imaging in Alzheimer's disease
	Wang DW, Ding SL, Bian XL, Zhou SY, Yang H, Wang P
4637	Comparison of ocular axis and corneal diameter between entropion and non-entropion eyes in children with congenital glaucoma
	Wang Y, Hou ZJ, Wang HZ, Hu M, Li YX, Zhang Z
	Observational Study
4644	Risk factors for postoperative delayed gastric emptying in ovarian cancer treated with cytoreductive surgery and hyperthermic intraperitoneal chemotherapy
	Cui GX, Wang ZJ, Zhao J, Gong P, Zhao SH, Wang XX, Bai WP, Li Y
4654	Clinical characteristics, gastrointestinal manifestations and outcomes of COVID-19 patients in Iran; does the location matters?
	Mokarram P, Dalivand MM, Pizuorno A, Aligolighasemabadi F, Sadeghdoust M, Sadeghdoust E, Aduli F, Oskrochi G, Brim H, Ashktorab H
4668	AWGS2019 vs EWGSOP2 for diagnosing sarcopenia to predict long-term prognosis in Chinese patients with gastric cancer after radical gastrectomy
	Wu WY, Dong JJ, Huang XC, Chen ZJ, Chen XL, Dong QT, Bai YY



Contents

Thrice Monthly Volume 9 Number 18 June 26, 2021

Prospective Study

4681 Clinical outcomes and 5-year follow-up results of keratosis pilaris treated by a high concentration of glycolic acid

Tian Y, Li XX, Zhang JJ, Yun Q, Zhang S, Yu JY, Feng XJ, Xia AT, Kang Y, Huang F, Wan F

Randomized Controlled Trial

4690 Tenofovir disoproxil fumarate in Chinese chronic hepatitis B patients: Results of a multicenter, doubleblind, double-dummy, clinical trial at 96 weeks

Chen XF, Fan YN, Si CW, Yu YY, Shang J, Yu ZJ, Mao Q, Xie Q, Zhao W, Li J, Gao ZL, Wu SM, Tang H, Cheng J, Chen XY, Zhang WH, Wang H, Xu ZN, Wang L, Dai J, Xu JH

SYSTEMATIC REVIEWS

Mesenteric ischemia in COVID-19 patients: A review of current literature 4700 Kerawala AA, Das B, Solangi A

4709 Role of theories in school-based diabetes care interventions: A critical review An RP, Li DY, Xiang XL

CASE REPORT

- 4721 Alport syndrome combined with lupus nephritis in a Chinese family: A case report Liu HF, Li Q, Peng YQ
- 4728 Botulinum toxin injection for Cockayne syndrome with muscle spasticity over bilateral lower limbs: A case report

Hsu LC, Chiang PY, Lin WP, Guo YH, Hsieh PC, Kuan TS, Lien WC, Lin YC

- 4734 Meigs' syndrome caused by granulosa cell tumor accompanied with intrathoracic lesions: A case report Wu XJ, Xia HB, Jia BL, Yan GW, Luo W, Zhao Y, Luo XB
- 4741 Primary mesonephric adenocarcinoma of the fallopian tube: A case report Xie C, Shen YM, Chen QH, Bian C
- 4748 Pancreas-preserving duodenectomy for treatment of a duodenal papillary tumor: A case report Wu B, Chen SY, Li Y, He Y, Wang XX, Yang XJ
- 4754 Pheochromocytoma with abdominal aortic aneurysm presenting as recurrent dyspnea, hemoptysis, and hypotension: A case report Zhao HY, Zhao YZ, Jia YM, Mei X, Guo SB

4760 Minimally invasive removal of a deep-positioned cannulated screw from the femoral neck: A case report Yang ZH, Hou FS, Yin YS, Zhao L, Liang X

4765 Splenic Kaposi's sarcoma in a human immunodeficiency virus-negative patient: A case report Zhao CJ, Ma GZ, Wang YJ, Wang JH



World Journal of Clinical Cases		
Conte	nts Thrice Monthly Volume 9 Number 18 June 26, 2021	
4772	Neonatal syringocystadenoma papilliferum: A case report	
	Jiang HJ, Zhang Z, Zhang L, Pu YJ, Zhou N, Shu H	
4778	Disappeared intralenticular foreign body: A case report	
	Xue C, Chen Y, Gao YL, Zhang N, Wang Y	
4783	Femoral neck stress fractures after trampoline exercise: A case report	
	Nam DC, Hwang SC, Lee EC, Song MG, Yoo JI	
4789	Collision carcinoma of the rectum involving neuroendocrine carcinoma and adenocarcinoma: A case report	
	Zhao X, Zhang G, Li CH	
4797	Therapeutic effect of autologous concentrated growth factor on lower-extremity chronic refractory wounds: A case report	
	Liu P, Liu Y, Ke CN, Li WS, Liu YM, Xu S	
4803	Cutaneous myiasis with eosinophilic pleural effusion: A case report	
	Fan T, Zhang Y, Lv Y, Chang J, Bauer BA, Yang J, Wang CW	
4810	Severe hematuria due to vesical varices in a patient with portal hypertension: A case report	
	Wei ZJ, Zhu X, Yu HT, Liang ZJ, Gou X, Chen Y	
4817	Rare coexistence of multiple manifestations secondary to thalamic hemorrhage: A case report	
	Yu QW, Ye TF, Qian WJ	
4823	Anderson-Fabry disease presenting with atrial fibrillation as earlier sign in a young patient: A case report	
	Kim H, Kang MG, Park HW, Park JR, Hwang JY, Kim K	
4829	Long-term response to avelumab and management of oligoprogression in Merkel cell carcinoma: A case report	
	Leão I, Marinho J, Costa T	
4837	Central pontine myelinolysis mimicking glioma in diabetes: A case report	
	Shi XY, Cai MT, Shen H, Zhang JX	
4844	Microscopic transduodenal excision of an ampullary adenoma: A case report and review of the literature	
	Zheng X, Sun QJ, Zhou B, Jin M, Yan S	
4852	Growth hormone cocktail improves hepatopulmonary syndrome secondary to hypopituitarism: A case report	
	Ji W, Nie M, Mao JF, Zhang HB, Wang X, Wu XY	
4859	Low symptomatic COVID-19 in an elderly patient with follicular lymphoma treated with rituximab-based immunotherapy: A case report	
	Łącki S, Wyżgolik K, Nicze M, Georgiew-Nadziakiewicz S, Chudek J, Wdowiak K	



Conte	World Journal of Clinical Cases
conte	Thrice Monthly Volume 9 Number 18 June 26, 2021
4866	Adult rhabdomyosarcoma originating in the temporal muscle, invading the skull and meninges: A case report
	Wang GH, Shen HP, Chu ZM, Shen J
4873	<i>Listeria monocytogenes</i> bacteremia in a centenarian and pathogen traceability: A case report <i>Zhang ZY, Zhang XA, Chen Q, Wang JY, Li Y, Wei ZY, Wang ZC</i>

Contents

Thrice Monthly Volume 9 Number 18 June 26, 2021

ABOUT COVER

Editorial Board Member of World Journal of Clinical Cases, Shingo Tsujinaka, MD, PhD, Assistant Professor, Senior Lecturer, Surgeon, Department of Surgery, Saitama Medical Center, Jichi Medical University, Saitama 330-8503, Japan. tsujinakas@omiya.jichi.ac.jp

AIMS AND SCOPE

The primary aim of World Journal of Clinical Cases (WJCC, World J Clin Cases) is to provide scholars and readers from various fields of clinical medicine with a platform to publish high-quality clinical research articles and communicate their research findings online.

WJCC mainly publishes articles reporting research results and findings obtained in the field of clinical medicine and covering a wide range of topics, including case control studies, retrospective cohort studies, retrospective studies, clinical trials studies, observational studies, prospective studies, randomized controlled trials, randomized clinical trials, systematic reviews, meta-analysis, and case reports.

INDEXING/ABSTRACTING

The WJCC is now indexed in Science Citation Index Expanded (also known as SciSearch®), Journal Citation Reports/Science Edition, Scopus, PubMed, and PubMed Central. The 2020 Edition of Journal Citation Reports® cites the 2019 impact factor (IF) for WJCC as 1.013; IF without journal self cites: 0.991; Ranking: 120 among 165 journals in medicine, general and internal; and Quartile category: Q3. The WJCC's CiteScore for 2019 is 0.3 and Scopus CiteScore rank 2019: General Medicine is 394/529.

RESPONSIBLE EDITORS FOR THIS ISSUE

Production Editor: Ji-Hong Lin; Production Department Director: Xiang Li; Editorial Office Director: Jin-Lei Wang.

NAME OF JOURNAL	INSTRUCTIONS TO AUTHORS
World Journal of Clinical Cases	https://www.wignet.com/bpg/gerinfo/204
ISSN	GUIDELINES FOR ETHICS DOCUMENTS
ISSN 2307-8960 (online)	https://www.wjgnet.com/bpg/GerInfo/287
LAUNCH DATE	GUIDELINES FOR NON-NATIVE SPEAKERS OF ENGLISH
April 16, 2013	https://www.wjgnet.com/bpg/gerinfo/240
FREQUENCY	PUBLICATION ETHICS
Thrice Monthly	https://www.wjgnet.com/bpg/GerInfo/288
EDITORS-IN-CHIEF	PUBLICATION MISCONDUCT
Dennis A Bloomfield, Sandro Vento, Bao-Gan Peng	https://www.wjgnet.com/bpg/gerinfo/208
EDITORIAL BOARD MEMBERS	ARTICLE PROCESSING CHARGE
https://www.wjgnet.com/2307-8960/editorialboard.htm	https://www.wjgnet.com/bpg/gerinfo/242
PUBLICATION DATE	STEPS FOR SUBMITTING MANUSCRIPTS
June 26, 2021	https://www.wjgnet.com/bpg/GerInfo/239
COPYRIGHT	ONLINE SUBMISSION
© 2021 Baishideng Publishing Group Inc	https://www.f6publishing.com

© 2021 Baishideng Publishing Group Inc. All rights reserved. 7041 Koll Center Parkway, Suite 160, Pleasanton, CA 94566, USA E-mail: bpgoffice@wjgnet.com https://www.wjgnet.com



W J C C World Journal of Clinical Cases

Submit a Manuscript: https://www.f6publishing.com

World J Clin Cases 2021 June 26; 9(18): 4837-4843

DOI: 10.12998/wjcc.v9.i18.4837

ISSN 2307-8960 (online)

CASE REPORT

Central pontine myelinolysis mimicking glioma in diabetes: A case report

Xiao-Yong Shi, Meng-Ting Cai, Hao Shen, Jin-Xia Zhang

ORCID number: Xiao-Yong Shi 0000-0003-2466-9211; Meng-Ting Cai 0000-0003-1835-5734; Hao Shen 0000-0003-1835-5733; Jin-Xia Zhang 0000-0001-6088-5638.

Author contributions: Shi XY contributed literature review, initial draft manuscript preparation; Cai MT contributed literature review, initial draft manuscript preparation, provided radiology images; Shen H contributed patient management, provided clinical data; Zhang JX contributed concept and design of the study, final approval of the version to be published; all authors read and approved the final manuscript.

Informed consent statement: The patient provided informed written consent prior to study enrollment.

Conflict-of-interest statement: The authors declare that they have no competing interests.

CARE Checklist (2016) statement:

The authors have read the CARE Checklist (2016), and the manuscript was prepared and revised according to the CARE Checklist (2016).

Open-Access: This article is an open-access article that was selected by an in-house editor and fully peer-reviewed by external

Xiao-Yong Shi, Department of Brain Center, Affiliated Zhejiang Hospital, Zhejiang University School of Medicine, Hangzhou 310000, Zhejiang Province, China

Meng-Ting Cai, Department of Neurology, The Second Affiliated Hospital, School of Medicine, Zhejiang University, Hangzhou 310000, Zhejiang Province, China

Hao Shen, Department of Neurology, Hangzhou Hospital of Traditional Chinese Medicine, Hangzhou 310000, Zhejiang Province, China

Jin-Xia Zhang, Department of Clinical Psychology (Sleep Medical Center), Hangzhou TCM Hospital Affiliated to Zhejiang Chinese Medical University, Hangzhou 310000, Zhejiang Province, China

Corresponding author: Jin-Xia Zhang, MD, Doctor, Department of Clinical Psychology (Sleep Medical Center), Hangzhou TCM Hospital Affiliated to Zhejiang Chinese Medical University, No. 1630 Huanding Road, Hangzhou 310000, Zhejiang Province, China. zhangjinxia20000@163.com

Abstract

BACKGROUND

Central pontine myelinolysis (CPM) usually occurs during rapid correction of serum osmolality, typically with brainstem lesions presenting uniform signals following enhancement on magnetic resonance imaging (MRI). We report a case of CPM caused by diabetes, which was characterized by glioma-like imaging features and the patient responded well to corticosteroids.

CASE SUMMARY

A 49-year-old man with type 2 diabetes was admitted due to numbness and weakness for 6 mo with progressive aggravation for 2 wk. His complete blood count, serum electrolytes, renal and liver function parameters were within the normal range. MRI showed mass lesions in the brainstem, with unusually inhomogeneous signal intensity after contrast-enhanced scans. His symptoms worsened after hypoglycemic therapy. Due to his clinical history and examination results, CPM was considered the most likely diagnosis. Treatment with corticosteroids was administered with a methylprednisolone pulse in the acute phase followed by dose tapering. During the 8-mo follow-up period, his clinical symptoms and imaging features significantly improved.

CONCLUSION



reviewers. It is distributed in accordance with the Creative Commons Attribution NonCommercial (CC BY-NC 4.0) license, which permits others to distribute, remix, adapt, build upon this work non-commercially, and license their derivative works on different terms, provided the original work is properly cited and the use is non-commercial. See: htt p://creativecommons.org/License s/by-nc/4.0/

Manuscript source: Unsolicited manuscript

Specialty type: Medicine, research and experimental

Country/Territory of origin: China

Peer-review report's scientific quality classification

Grade A (Excellent): 0 Grade B (Very good): B, B, B Grade C (Good): C Grade D (Fair): 0 Grade E (Poor): 0

Received: February 5, 2021 Peer-review started: February 5, 2021 First decision: March 7, 2021 Revised: March 9, 2021 Accepted: March 31, 2021 Article in press: March 31, 2021 Published online: June 26, 2021

P-Reviewer: Momčilović S, Moreira TMM S-Editor: Gao CC L-Editor: Webster JR P-Editor: Li X



Diabetes could rarely be accompanied by CPM, and patients who experience this neurological complication could benefit from corticosteroid treatment. Clinicians should recognize the special relationship between diabetes and CPM, and improve awareness of early identification and appropriate treatment.

Key Words: Central pontine myelinolysis; Diabetes; Imaging; Glioma; Corticosteroids; Case report

©The Author(s) 2021. Published by Baishideng Publishing Group Inc. All rights reserved.

Core Tip: Central pontine myelinolysis (CPM) usually occurs during rapid correction of serum osmolality. We describe a 49-year-old man with type 2 diabetes who developed CPM without a history of hyponatremia or other common causes. Lesions in his brainstem showed atypical glioma-like inhomogeneous signal intensity on contrastenhanced magnetic resonance imaging. He recovered after methylprednisolone pulse therapy in the acute phase and subsequent dose tapering. Our patient revealed an unusual cause and imaging presentation of CPM, implying the benefits of corticosteroid therapy to outcomes. Thus, it might be helpful for clinicians on diagnostic and therapeutic decision in the future.

Citation: Shi XY, Cai MT, Shen H, Zhang JX. Central pontine myelinolysis mimicking glioma in diabetes: A case report. World J Clin Cases 2021; 9(18): 4837-4843 URL: https://www.wjgnet.com/2307-8960/full/v9/i18/4837.htm DOI: https://dx.doi.org/10.12998/wjcc.v9.i18.4837

INTRODUCTION

Central pontine myelinolysis (CPM) is a neurological disorder that frequently occurs after rapid correction of hyponatremia. It was first described as a disorder associated with alcoholics and malnutrition in 1959 by Adams et al[1], and was later known as osmotic demyelination syndrome[2]. The pathophysiology of CPM is not completely understood. Currently, CPM is considered a concentrated, frequently symmetric, noninflammatory demyelination within the central basis pontis. Other regions including the cerebral hemispheres, thalamus, basal nuclei, and cerebellum could also be affected, which is called 'extrapontine myelinolysis'[3]. Following too rapid correction of hyponatremia with intravenous fluids, the extracellular tonicity increases dramatically, while the intracellular osmoles fail to change in time, and water is then driven out of the brain cells. As a result, cellular edema develops with dysfunction of water regulation. The fiber tracts in these susceptible regions contain abundant compact white and gray matter which are compressed and further induce demyelination[3,4]. The lesions are frequently demonstrated as hypointense on T1-weighted imaging (T1WI), hyperintense on T2-weighted imaging (T2WI)/ fluid-attenuated inversion recovery (FLAIR), hyperintense on diffusion weighted imaging (DWI), and isointense or hypointense on apparent diffusion coefficient (ADC), yet with no abnormal enhanced signal. The regions appear as a classic-trident-shaped area. Prophylactic and supportive treatments predominate, without evidence of efficacy of adjunctive corticosteroid therapy[4]. Herein we describe a case of CPM caused by type 2 diabetes, showing glioma-like inhomogeneous signal intensity on contrast-enhanced magnetic resonance imaging (MRI). Methylprednisolone pulse therapy in the acute phase was followed by dose tapering, which improved the patient's clinical outcome.

CASE PRESENTATION

Chief complaints

A 49-year-old Chinese man was referred to our hospital due to chronic onset of numbness and weakness of the lower limbs for 6 mo, progressively worsening with abasia, blurred vision, and speech disorder for more than 2 wk.



History of present illness

The patient developed blurred vision and slight dysarthria after a 2-wk period of treatment for diabetes, corresponding to lesions in the brainstem were subsequently demonstrated on MRI. For further diagnosis and treatment, he was transferred to the emergency intensive care unit in Hangzhou Hospital of Traditional Chinese Medicine on June 8, 2020. At that time, he developed urinary retention and underwent indwelling catheterization.

History of past illness

Two weeks earlier, he was admitted to the local hospital due to big toe gangrene of his right foot associated with apparent thirst and urorrhagia. Initial laboratory examinations found an extremely high serum glucose (GLU) level of 450 mg/dL with a normal range of electrolytes, hematological parameters and biochemical markers of hepatic and renal function. Considering further possible examinations, as well as his unremarkable medical history, negative personal and family history, he was then diagnosed with type 2 diabetes. Treatment including hypoglycemic therapy [intravenous regular insulin (0.1 U/kg) and subcutaneous biphasic insulin aspart after which GLU was controlled in the normal range], toe amputation, and other symptomatic supportive therapies were underwent.

Personal and family history

The patient had no previous medical history.

Physical examination

Neurological examination on admission showed normal vital signs, consciousness, depression, roughly impaired visual acuity of both eyes, dysarthria, decreased muscle strength (4/5, Medical Research Council scale), hypoesthesia, and the disappearance of tendon reflexes in all extremities. However, there was no pathological reflex.

Laboratory examinations

Blood and biochemical evaluation showed a white blood cell count of $10/\mu$ L, Creactive protein of 44 mg/L, GLU of 270 mg/dL, hemoglobin of 92 g/L, erythrocyte sedimentation rate of 94, Hb1Ac of 8.9%, and osmolality of 327.66 mOsm/kg. Serum levels of sodium, potassium, calcium and magnesium were 140.8 mmol/dL, 3.81 mmol/L, 8 mg/dL and 1.9 mg/dL, respectively. Urine analysis showed the presence of GLU and protein without ketone bodies, and a later urine culture revealed Proteus mirabilis infection. Other tests including arterial blood gas analysis and hepatorenal function were within the normal range. Chest computed tomography revealed inflammatory areas in both lungs and bilateral pleural effusion. A lumbar puncture was performed and disclosed elevated levels of cerebrospinal fluid (CSF) protein (1040 mg/L) and GLU (5.9 mmol/L), with normal pressure (150 mmH₂O) and cellular (1/µL). The oligoclonal band, serum antibodies to aquaporin 4, myelin oligodendrocyte glycoprotein and glial fibrillary acidic protein, as well as common antibodies to autoimmune encephalitis in CSF were all negative.

Imaging examinations

Brain contrast-enhanced MRI found diffuse lesions in the brainstem with inhomogeneous signal enhancement, which appeared like glioma and tumefactive demyelinating disease (TDL) after admission (Figure 1). MR spectroscopy revealed an elevated choline peak and lactate/lipid peak, and hypertonic demyelinating encephalopathy was considered. No lesions were observed on spinal MRI.

FINAL DIAGNOSIS

According to his clinical manifestations and auxiliary examination results, CPM secondary to hyperosmolar hyperglycemia was established as a most probable diagnosis finally.

TREATMENT

He was administered anti-inflammatory therapy. In consideration that his condition



Shi XY et al. Tumor-like imaging in diabetes

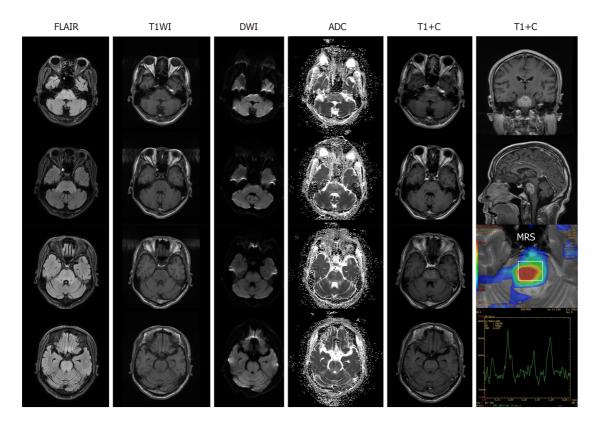

Figure 1 Magnetic resonance imaging manifestations on admission. Each column shows the imaging features in a different cross-section of the corresponding sequence. The lesions on admission were distributed diffusely in the brainstern, especially in the lower pons. Magnetic resonance imaging on admission showed hyperintensity on fluid-attenuated inversion recovery, relative hypointensity on T1-weighted image, slight hyperintensity on diffusion weighted imaging, heterogeneous intensity on apparent diffusion coefficient, with apparent corresponding hyperintensity on contrast-enhanced T1-weighted image. Magnetic resonance spectroscopy showed the elevated choline peak and lactate/lipid peak. ADC: Apparent diffusion coefficient; DWI: Diffusion weighted imaging; FLAIR: Fluid-attenuated inversion recovery; MRS: Magnetic resonance spectroscopy; T1WI: T1-weighted image; T1+C: Contrast-enhanced T1-weighted image.

> progressively worsened, and the diagnosis of TDL could not be completely ruled out, corticosteroids were given as anti-inflammatory therapy on June 16. Following intravenous methylprednisolone pulse therapy (methylprednisolone 500 mg for 3 d, 250 mg for 3 d, 80 mg for 3 d), with fluctuating GLU (200 mg/dL to 280 mg/dL), his symptoms gradually resolved. Oral prednisolone was administered as sequential treatment (60 mg/d for 1 wk), followed by gradual dose tapering (10 mg/wk).

OUTCOME AND FOLLOW-UP

Articulation function, numbress and weakness of the limbs had almost disappeared on discharge after 1 mo of treatment. In the 2-wk follow-up period, all symptoms were resolved except for mild persistent gait disturbance, with similar imaging findings to the previously obtained images. After 3-mo of follow-up, rehabilitation had improved, and a normal range of electrolytes, arterial blood gas analysis, and hepatorenal function were observed. MRI manifestations on reexamination indicated reduced lesion volume and the lesions had almost disappeared in bilateral cerebral peduncles, along with disappearance of enhanced lesions (Figure 2). In addition, his pulmonary and urinary tract infections had resolved. He could walk unassisted and was treated with oral hypoglycemic drugs merely to control his GLU levels. In the latest follow-up, his functional state was restored and he carried out simple daily life activities independently.

DISCUSSION

Currently, CPM is considered a rare complication of uncontrolled diabetes, which is supported by several reports in patients diagnosed with CPM secondary to hyperosmolar hyperglycemia^[5-9]. In one such case report^[5], a 28-year-old female



WJCC | https://www.wjgnet.com

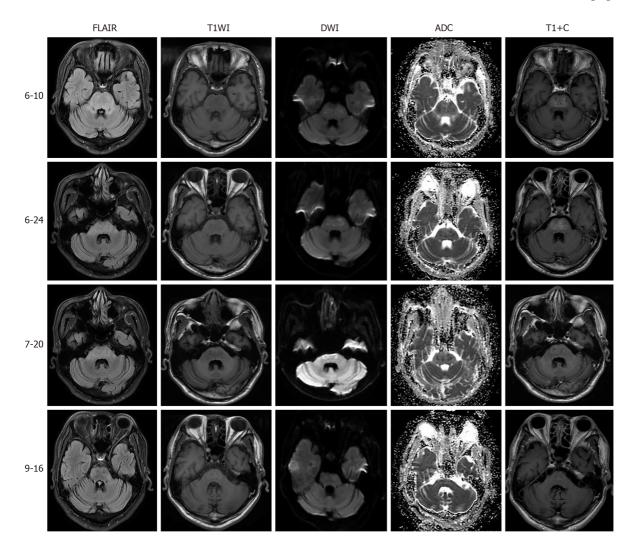

Figure 2 Imaging changes during follow-up. Each row shows the imaging features in the same cross-section from different sequences at different times. The first row demonstrated the initial appearance of lesions after admission (6-10). After 8-d of treatment with corticosteroids (6-24), his lesions have shrunk with decreasing signal intensity. During follow-up (7-20 and 9-16), imaging showed further improvement, without apparent enhanced signals. ADC: Apparent diffusion coefficient; DWI: Diffusion weighted imaging; FLAIR: Fluid-attenuated inversion recovery; T1WI: T1-weighted image; T1+C: Contrast-enhanced T1-weighted image.

with type 1 diabetes presented with an asymptomatic pontine lesion (named "asymptomatic pontine lesion") and diabetic amyotrophy following rapid treatment of poor glycemic control. Other reports also indicated that patients with diabetes presented with brainstem dysfunction and revealed a CPM-like lesion on MRI[6-8]. For instance, a 20-year-old female with type 1 diabetes was reported to have an acute onset of spastic quadriparesis with dysarthria and mild ataxia[6]. In addition, a 45year-old woman presented to the emergency department with an unsteady gait, dizziness and right-sided weakness[7]. Similarly, a 45-year-old male with a past medical history of type 2 diabetes, hypertension, stage V chronic kidney disease and hypothyroidism presented with a 2-wk history of intermittent episodes of gait imbalance, slurred speech and inappropriate laughter[8]. All these patients showed no obvious severe electrolyte abnormalities, were treated conservatively and gradually improved. However, a 29-year-old male with diabetic ketoacidosis and a history of surgical repair of a ventricular septal defect was found to have leukocytosis, severe metabolic acidosis, hypokalemia, and hyperglycemia, and was treated with a large amount of sodium bicarbonate and potassium chloride, which resulted in the development of CPM[9].

The following theories on the pathogenesis of CPM have been proposed[8,10]: (1) subacute cellular dysfunction induced by prolonged hyperglycemia; (2) osmotic demyelination caused by the rapid correction of osmolality, in relation to fluctuating GLU levels; and (3) demyelination secondary to hypertonic insult related to hyperglycemia. Our patient developed symptoms mainly of chronic hyperglycemia and fluctuating levels of GLU, indicating their probable correlation. Thus, the correction of hyperglycemia should be performed with caution.

WJCC | https://www.wjgnet.com

The lesions in our patient were unusual, and appeared glioma-like. Due to damage of the blood-brain barrier (BBB) and subsequent penetration of the contrast medium, the lesions of glioma usually present with variable signals, typically with inhomogeneous enhancement following contrast administration[11,12]. The signals in our case can be explained by partial damage to the BBB, as a result of chronic hyperglycemia and repeated changes in GLU concentrations between the blood and CSF[13]. However, without biopsy results, a positive therapeutic response and the imaging features were suggestive of glioma. Further follow-up could be helpful for a definite diagnosis. In general, given its therapeutic safety and acceptability, conservative therapy should be considered prior to invasive examination or surgery. Thus, it is critical to recognize and distinguish metabolic diseases from tumor or other intracranial mass lesions.

The therapeutic effect of corticosteroids is uncertain in CPM[4]. Corticosteroids demonstrate a 'double-edged sword'. They can improve the vascular inflammatory reaction and lessen permeability and edema. In contrast, their side-effects such as altering blood GLU concentrations might further aggravate tissue damage due to hyperglycemia[14]. With rapid disease progression and suspected TDL, we treated our patient with corticosteroids[15]. However, we tapered the dose of corticosteroids relatively quickly for better control of GLU. As a result, the patient achieved a positive prognosis during follow-up. However, the efficacy of hypoglycemic treatment alone or in combination with corticosteroids remains unknown. Further studies are needed to compare their curative value.

CONCLUSION

CPM may be caused by diabetes, and could be associated with poorly controlled frequent hyponatremia. The imaging features could mimic glioma, with atypical inhomogeneous signal intensity on contrast-enhanced MRI. As a frequent disease in various hospital departments, early identification should be performed when patients with diabetes develop neurological symptoms especially with glioma-like imaging features. Tentative treatment with corticosteroids might be effective and improve the prognosis.

REFERENCES

- Adams RD, Victor M, Mancall EL. Central pontine myelinolysis: a hitherto undescribed disease occurring in alcoholic and malnourished patients. AMA Arch Neurol Psychiatry 1959; 81: 154-172 [PMID: 13616772]
- 2 Alleman AM. Osmotic demyelination syndrome: central pontine myelinolysis and extrapontine myelinolysis. Semin Ultrasound CT MR 2014; 35: 153-159 [PMID: 24745890 DOI: 10.1053/j.sult.2013.09.009]
- Wang YF, Parpura V. Astroglial Modulation of Hydromineral Balance and Cerebral Edema. Front 3 Mol Neurosci 2018; 11: 204 [PMID: 29946238 DOI: 10.3389/fnmol.2018.00204]
- 4 Shah MK, Mandayam S, Adrogué HJ. Osmotic Demyelination Unrelated to Hyponatremia. Am J Kidney Dis 2018; 71: 436-440 [PMID: 29277507 DOI: 10.1053/j.ajkd.2017.10.010]
- Shimizu Y, Kozawa J, Hayakawa T, Sakai Y, Kimura T, Kitamura T, Murase S, Tanaka H, Maeda N, 5 Otsuki M, Matsuoka T, Mochizuki H, Iwahashi H, Shimomura I. Asymptomatic Pontine Lesion and Diabetic Amyotrophy after Rapid Improvement of Poor Glycemic Control in a Patient with Type 1 Diabetes. Intern Med 2019; 58: 3433-3439 [PMID: 31391398 DOI: 10.2169/internalmedicine.2835-19]
- Sharma C, Kumawat BL, Panchal M, Shah M. Osmotic demyelination syndrome in type 1 diabetes in the absence of dyselectrolytaemia: an overlooked complication? BMJ Case Rep 2017; 2017 [PMID: 28500261 DOI: 10.1136/bcr-2016-219148]
- Saini M, Mamauag MJ, Singh R. Central pontine myelinolysis: a rare presentation secondary to 7 hyperglycaemia. Singapore Med J 2015; 56: e71-e73 [PMID: 25917480 DOI: 10.11622/smedj.2015065]
- Talluri S, Charumathi R, Khan M, Kissell K. Atypical presentation of central pontine myelinolysis in hyperglycemia. Endocrinol Diabetes Metab Case Rep 2017; 2017 [PMID: 28924482 DOI: 10.1530/EDM-17-0064]
- 9 Hsieh HC, Wu SH, Chiu CC, Ko KC. Excessive Sodium Bicarbonate Infusion May Result in Osmotic Demvelination Syndrome During Treatment of Diabetic Ketoacidosis: A Case Report. Diabetes Ther 2019; 10: 765-771 [PMID: 30843157 DOI: 10.1007/s13300-019-0592-8]
- 10 Reijnders TDY, Janssen WMT, Niamut SML, Kramer AB. Role of Risk Factors in Developing Osmotic Demyelination Syndrome During Correction of Hyponatremia: A Case Study. Cureus 2020;



12: e6547 [PMID: 32042522 DOI: 10.7759/cureus.6547]

- Andereggen L, Remonda L. Pontine Neoplasm or Myelinolysis Despite Normal Sodium Levels. 11 World Neurosurg 2020; 140: 63-64 [PMID: 32416240 DOI: 10.1016/j.wneu.2020.05.061]
- 12 Hardy TA. Pseudotumoral demyelinating lesions: diagnostic approach and long-term outcome. Curr Opin Neurol 2019; 32: 467-474 [PMID: 30844860 DOI: 10.1097/WCO.00000000000683]
- Wei J, Li XY, Zhang Y. Central nervous system Cryptococcoma mimicking demyelinating disease: a 13 case report. BMC Neurol 2020; 20: 297 [PMID: 32787794 DOI: 10.1186/s12883-020-01880-4]
- 14 Vandewalle J, Luypaert A, De Bosscher K, Libert C. Therapeutic Mechanisms of Glucocorticoids. Trends Endocrinol Metab 2018; 29: 42-54 [PMID: 29162310 DOI: 10.1016/j.tem.2017.10.010]
- Siffrin V, Müller-Forell W, von Pein H, Zipp F. How to treat tumefactive demyelinating disease? 15 Mult Scler 2014; 20: 631-633 [PMID: 24347182 DOI: 10.1177/1352458513516891]





Published by Baishideng Publishing Group Inc 7041 Koll Center Parkway, Suite 160, Pleasanton, CA 94566, USA Telephone: +1-925-3991568 E-mail: bpgoffice@wjgnet.com Help Desk: https://www.f6publishing.com/helpdesk https://www.wjgnet.com

